

Journal: *Cardiovascular Diagnosis and Therapy*

Manuscript ID: CDT-2020-ACHD-33

doi: 10.21037/cdt-21-256

Title: Tricuspid annular abnormalities following different surgical strategies in adults with corrected tetralogy of Fallot (results from the CSONGRAD Registry and MAGYAR-Path Study)

Corresponding author: Attila Nemes

Dear Dr. Nemes,

The proof of your manuscript is attached on the following pages. Please read through the document carefully to check for accuracy, reference citations, and figures and tables. Please also be aware a professional copyeditor may have edited your manuscript to comply with the CDT style requirements.

In addition to proofing the article, the following queries have arisen during the preparation of your paper. Please address the queries listed below by making the appropriate changes in the text.

If you have any other revisions that you would like to make, this will be the last opportunity to do so before the article is published. In particular, please ensure that the author's names and affiliations have been identified correctly, and the address of the corresponding author is correct.

If the changes cannot be easily described through email, please annotate this proof according to the annotation guidelines as detailed on the following page.

Query Reference	Query	Author's response
Q1	Please note that alterations cannot be made after you have approved for publication, irrespective of whether it is Online First.	
Q2	Author SURNAMES (family names) have been highlighted in red - please check that these are correct.	
Q3	Please check affiliations, correspondence details.	
Q4	Please check Acknowledgements section and confirm the Footnote.	
Q5	Please confirm the correctness and consistence of any data or numbers described in the text, abstract, figure and table (e.g., percentage).	
Q6	Figure 1 was not cited in main text - please provide an in-text citation.	
Q7	Please check and confirm all the highlighted contents in whole text.	

Once you have completed your revisions and/or addressed all the queries, or if you are satisfied with the proof in its existing form, please email: penglm@amegroups.com.

**To ensure the timely publication of your article,
please respond within 48 hours.**

Making corrections

Use Adobe Reader – available for free from <http://get.adobe.com/reader/> – to open the attached document.

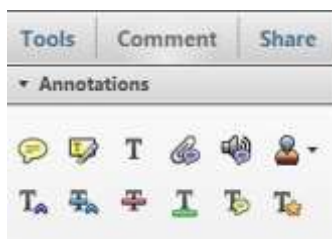

Figure 1 Adobe Acrobat X

Adobe Professional 7:

Tools → Commenting → show Commenting Toolbar

Adobe Reader 8:

Tools → Comments & Markup → show Comments and Markup Toolbar

Adobe Reader 10 and above:

Comment → choose either Sticky Note or Highlight Text

In-text edits Select the appropriate symbol and then click and drag over the text to be modified.

Replace : denotes where the text should be replaced with an alternative option

Strikethrough : crosses out the text

Underline : underlines the text

Add note to text : links selected text with a pop-up note

Sticky notes To make a note: choose the Sticky Note option and then click on a desired location



Changing the name: double-click and choose Options → Sticky Note Properties → General → insert desired name

To move: click anywhere (apart from the text field) and drag

To resize: click on the right or left hand order and drag

To close: click the box on the upper right corner; this does NOT delete your note

To delete: click and press the Delete keyboard button or right click and select delete from the drop-down menu

Highlighting This allows you can highlight parts of the text.



To highlight: select Highlight and then click and drag over the text to be highlighted. When finished, click on Highlight again to turn off the option.

To change the colour: double-click on the highlighted text and choose Options → Properties → Appearance → Color

Saving your changes:

Click on *File* → *Save* before closing the document.

For more detailed instructions on using Adobe Acrobat, please refer to

<http://www.adobe.com/support/acrobat/gettingstarted/>

Tricuspid annular abnormalities following different surgical strategies in adults with corrected tetralogy of Fallot (results from the CSONGRAD Registry and MAGYAR-Path Study)

Attila Nemes, Gergely Rácz, Árpád Kormányos, Nóra Ambrus, Kálmán Havasi

Department of Medicine, Medical Faculty, Albert Szent-Györgyi Clinical Center, University of Szeged, Szeged, Hungary

Contributions: (I) Conception and design: A Nemes; (II) Administrative support: A Nemes; (III) Provision of study materials or patients: A Nemes; (IV) Collection and assembly of data: G Rácz, Á Kormányos; (V) Data analysis and interpretation: G Rácz, Á Kormányos, A Nemes; (VI) Manuscript writing: All authors; (VII) Final approval of manuscript: All authors.

Correspondence to: Attila Nemes, MD, PhD, DSc, FESC. Department of Medicine, Medical Faculty, Albert Szent-Györgyi Clinical Center, University of Szeged, Semmelweis street 8, P.O. Box 427, Szeged H-6725, Hungary. Email: nemes.attila@med.u-szeged.hu.

Background: Although there is an increasing number of patients with corrected tetralogy of Fallot (cTOF), who reach adulthood due to these successful surgical procedures, some of them suffers from late complications, including functional tricuspid regurgitation (FTR). The purpose of the present study was to examine tricuspid annular (TA) abnormalities in adult cTOF patients and their relationship right atrial (RA) volumes respecting the cardiac cycle assessed by three-dimensional speckle-tracking echocardiography (3DSTE). Moreover, the effect of different surgical procedures on TA morphologic and functional parameters was examined as well.

Methods: The study comprised 24 cTOF patients (32.8 ± 13.5 years, 9 males) in which early palliative surgery and late total correction were performed in 12 cases (pcTOF), while early total reconstruction was performed in 12 subjects (etrTOF). Their results were compared to those of 33 matched healthy adults (36.7 ± 7.2 years, 15 males).

Results: Dilated end-systolic and end-diastolic TA morphologic parameters and their BSA-indexed counterpart could be detected in cTOF patients as compared to that of controls. These parameters were similar in TOF-early total reconstruction (etrTOF) and TOF-early palliation, late correction (pcTOF) patients. TA fractional area change (TAFAC) and fractional shortening (TAFS) proved to be reduced in cTOF patients as well as in etrTOF and pcTOF patients compared to controls. None of the TA morphologic and functional parameters showed any differences between etrTOF and pcTOF patients. Increased maximum preatrial contraction and minimum RA volumes could be detected in cTOF patients compared to controls, which correlated with TA dimensions.

Conclusions: TA is dilated with reduced function in adult patients with cTOF. TA dilation is related to RA volumes. etrTOF and pcTOF patients have similar TA dimensions and TA functional properties.

Keywords: Fallot; tricuspid annulus; three-dimensional (3D); speckle-tracking; echocardiography

Submitted Apr 22, 2021. Accepted for publication Jul 16, 2021.

doi: 10.21037/cdt-21-256

View this article at: <https://dx.doi.org/10.21037/cdt-21-256>

Introduction

Tetralogy of Fallot (TOF) is a conotruncal malformation characterized by the presence of a multilevel right ventricular (RV) outflow tract obstruction, leading to RV hypertrophy, and a malalignment ventricular septal defect (VSD) with aortic override (1,2). TOF is the most common congenital heart defect (CHD) accounting for 10% of the cases and in unrepaired patients, cyanosis could develop due to right-to-left shunt. Two surgical strategies are used in TOF patients in general: early palliation by creating artificial left-to-right shunts to provide adequate pulmonary blood flow followed by a late total reconstruction (pcTOF), or an early total reconstruction is performed (etrTOF) (3). Although there is an increasing number of patients with corrected TOF (cTOF), who reach adulthood due to these successful surgical procedures, some of them suffer from late complications like functional tricuspid regurgitation (FTR) (4).

Three-dimensional speckle-tracking echocardiography (3DSTE) can be used not only for detailed volumetric and functional assessment of certain cardiac chambers at the same time using the same virtually acquired 3D echocardiographic datasets, but to determine annular dimensions and functional properties as well (5-7). The purpose of the present study was to examine tricuspid annular (TA) abnormalities in adult cTOF patients and their relationship right atrial (RA) volumes respecting the cardiac cycle assessed by 3DSTE. Moreover, the effect of different surgical procedures on TA morphologic and functional parameters was also examined. We present the following article in accordance with the STROBE reporting checklist (available at <https://dx.doi.org/10.21037/cdt-21-256>).

Methods

Patient population

The present study comprised 24 adult patients with cTOF [mean age 32.8 ± 13.5 years, 15 males (62%)]. Data of these patients origin from a special registry for CHD patients treated and/or operated on at the Department of Pediatrics, Department of Heart Surgery, and 2nd Department of Medicine and Cardiology Center at the University of Szeged, Hungary since 1961. This registry is called as Registry of C(S)ONGenital cardiac Disease patients at the University of Szeged (CSONGRAD Registry) including data of more than 3000 CHD patients (8). In 12 cTOF patients, early palliative surgery and late total correction were performed (pcTOF), while early total reconstruction

was performed in 12 cTOF patients (etrTOF). Their results were compared with those of 33 age- and gender-matched healthy volunteers, who had no known disorders, diseases or other pathological conditions, risk factors, did not receive any drugs and showed negative echocardiographic and electrocardiographic findings. All cTOF patients and healthy controls underwent transthoracic 2-dimensional (2D) Doppler echocardiography and 3DSTE. The present study serves as a part of the Motion Analysis of the heart and Great vessels by 3DSTE in Pathological cases (MAGYAR-Path) Study. Myocardial mechanics and valvular abnormalities were examined extensively in cTOF patients in this study among others. Informed consent was given by all cTOF patients and healthy controls. Institutional human research committee of the University of Szeged approved the study under the registration number 71/2011 (and updated versions). The study was conducted in accordance with the Declaration of Helsinki (as revised in 2013).

M-mode and 2D Doppler echocardiography

Toshiba Artida™ cardiac ultrasound tool (Toshiba Medical Systems, Tokyo, Japan) attached with 1-5 MHz PST-30SBP phased-array transducer was used for 2D Doppler echocardiographic examinations. Left ventricular dimensions and volumes, ejection fraction and left atrial diameter were measured according to the guidelines (9). Doppler echocardiography was used for quantification of valvular regurgitations and stenoses and for measurement of left ventricular (LV) transmitral E and A wave as features of LV diastolic function. Tricuspid annular plane systolic excursion (TAPSE) was also determined by M-mode echocardiography (MME) as a quantitative feature of longitudinal movement of the TA and RV function (10,11).

3DSTE

3DSTE analysis was carried out using the same Toshiba Artida™ cardiac ultrasound equipment (Toshiba Medical Systems, Tokyo, Japan) attached to a 1-4 MHz matrix phased-array PST-25SX transducer (6). Two-step analysis was performed, first data acquisition was made of six wedge-shaped subvolumes within a single breath-hold from the transthoracic apical window, then the software created a full volume pyramid-shaped 3D dataset. The second step proved to be the data analysis, when using 3D Wall Motion Tracking software version 2.7 (Toshiba Medical Systems, Tokyo, Japan), data were presented in apical two- (AP2CH) 97

and four-chamber (AP4CH) views.

3DSTE-derived analysis of the tricuspid annulus

For analysis of TA parameters, planes were optimized on these long-axis views to create an 'en-face' view of the TA on C7 short-axis view (12). End-diastolic (just before tricuspid valve closure) and end-systolic (just before tricuspid valve opening) measurements were performed:

TA morphological parameters

(I) TA diameter (TAD) = perpendicular line drawn from the peak of MA curvature to the middle of the straight MA border;

(II) TA area (TAA), measured by planimetry;

(III) TA perimeter (TAP), measured by planimetry;

TA functional features

(I) TA fractional shortening (TAFS) = [(end-diastolic TAD – end-systolic TAD)/end-diastolic TAD] ×100;

(II) TA fractional area change (TAFAC) = [(end-diastolic TAA – end-systolic TAA)/end-diastolic TAA] ×100.

3DSTE-derived measurement of RA volumes

For measurement of RA volumetric parameters, a 3D model of the RA was created by using the same software demonstrated in recent studies (13). Shortly, following image optimizations, edges of the TA and the endocardial side of the superior RA region were defined and then the endocardial RA surface was reconstructed. Using the 3D cast of the RA, the following volumetric RA parameters were calculated:

(I) V_{\max} : end-systolic RA volume [largest left atrium (LA) volume before tricuspid valve opening];

(II) V_{preA} : early diastolic RA volume (detected on ECG before atrial contraction at time of P wave);

(III) V_{\min} : late diastolic RA volume (smallest RA volume before tricuspid valve closure).

Statistical analysis

Continuous and categorical variables are presented as mean values ± standard deviation and frequencies and percentages, respectively. Levene's test was used to assess homogeneity of variances. Student's *t*-test was used in normally distributed data, while Mann-Whitney Wilcoxon test was used in case of not normally distributed data. Chi-squared test and Fisher's exact test were used for statistical analysis

of categorical variables. All tests proved to be 2-sided and $P<0.05$ was considered to be statistically significant. Medcalc software package was used for statistical analysis (MedCalc, Mariakerke, Belgium).

Results

Clinical data

From the 24 adult cTOF patients, 12 had palliative surgery first [modified Blalock-Taussig (n=9), Waterston-Cooley (n=1) shunts, or Brock procedure (n=2)] (mean age at the palliation: 2.4 ± 2.1 years, median age: 1.4 years, interquartile range: 3.5 years) followed by a late total correction (mean age at the total correction: 6.9 ± 6.7 years, median age: 5.5 years, interquartile range: 6.5 years) (pcTOF group). Early total correction was performed in another 12 TOF patients (mean age at the repair: 3.9 ± 3.1 years, median age: 5.0 years, interquartile range: 5.0 years) (etrTOF group). Demographic data and risk factors and their distribution in the cTOF group and subgroups and in controls are presented in Table 1.

2D echocardiographic data

Left atrial and left ventricular dimensions in controls and in patients with cTOF and in subgroups are presented in Table 1. TAPSE proved to be 18.7 ± 3.2 mm in cTOF patients, which did not differ between TOF-early total reconstruction (etrTOF) and TOF-early palliation, late correction (pcTOF) patients (18.8 ± 2.0 vs. 18.6 ± 4.1 mm, $P=\text{ns}$). Valvular regurgitations and their severity expressed in grades are presented in Table 1. Mean RV pressure was 14.3 ± 2.1 mmHg without residual pulmonary stenosis or narrowing of a pulmonary artery branch.

3DSTE

Dilated end-systolic and end-diastolic TA morphologic parameters and their BSA-indexed counterpart could be detected in cTOF patients as compared to controls (Table 2). TAFAC and TAFS proved to be reduced in cTOF patients as well as in etrTOF and pcTOF patients compared to controls. None of TA morphologic and functional parameter showed any differences between etrTOF and pcTOF patients. Increased maximum (64.0 ± 32.1 vs. 36.9 ± 9.5 mL, $P<0.05$), preatrial contraction (56.2 ± 30.9 vs. 30.5 ± 9.3 mL, $P<0.05$) and minimum (48.6 ± 31.9 vs. 24.0 ± 8.4 mL,

Table 1 Baseline demographic and 2D Doppler echocardiographic data in patients with tetralogy of Fallot and controls

Parameters	Controls (n=33)	All cTOF patients (n=24)	EtrTOF patients (n=12)	PcTOF patients (n=12)
Risk factors				
Age (years)	36.7±7.2	32.8±13.5	32.6±14.5	33.7±15.0
Male gender [%]	15 [45]	9 [41]	7 [58]	3 [25]
Hypertension [%]	0 [0]	5 [22]	2 [17]*	4 [33]*
Diabetes mellitus [%]	0 [0]	0 [0]	0 [0]	0 [0]
Hypercholesterolaemia [%]	0 [0]	1 [4]	0 [0]	1 [8]
Two-dimensional echocardiography				
LA diameter (mm)	38.4±3.2	41.3±6.5	41.2±7.2	41.3±6.0
LV end-diastolic diameter (mm)	48.5±2.8	50.1±14.1	47.3±5.6	47.9±5.6
LV end-diastolic volume (mL)	108.7±19.4	106.8±30.3	107.8±29.9	107.8±29.9
LV end-systolic diameter (mm)	32.1±2.1	30.7±5.7	30.7±5.1	30.7±6.4
LV end-systolic volume (mL)	37.9±7.0	38.0±19.9	37.7±20.0	38.4±20.6
Interventricular septum (mm)	9.2±1.0	9.8±1.5	9.5±1.1	10.1±1.9
LV posterior wall (mm)	8.9±1.0	9.5±1.4	9.3±1.4	9.8±1.4
LV ejection fraction (%)	65.1±2.4	65.5±8.7	65.5±6.3	65.5±10.9
Mitral regurgitation [%]				
Grade 1	0 [0]	13 [54]*	5 [41]*	8 [75]*
Grade 2	0 [0]	2 [8]	1 [8]	1 [8]
Tricuspid regurgitation [%]				
Grade 1	0 [0]	9 [37]*	6 [50]*	3 [25]*
Grade 2	0 [0]	11 [46]*	5 [42]*	6 [50]*
Grade 3	0 [0]	1 [4]	1 [8]	0 [0]
Grade 4	0 [0]	2 [8]	0 [0]	2 [16]*

*, P<0.05 vs. controls. 2D, two-dimensional; cTOF, corrected tetralogy of Fallot; etrTOF, TOF-early total reconstruction; pcTOF, TOF-early palliation, late correction; LA, left atrial; LV, left ventricular.

P<0.05) RA volumes could be detected in cTOF patients compared to controls.

Correlations

End-diastolic TAD and TAA correlated with Vmax (r=0.58, P=0.05 and r=0.63, P=0.04, respectively), VpreA (r=0.50, P=0.05 and r=0.57, P=0.04, respectively) and Vmin (r=0.76, P=0.03 and r=0.76, P=0.05, respectively). Similarly, end-systolic TAD and TAA correlated with Vmax (r=0.57, P=0.05 and r=0.63, P=0.05, respectively), VpreA (r=0.59, P=0.03 and r=0.55, P=0.05, respectively) and Vmin (r=0.76, P=0.04 and r=0.73, P=0.05, respectively), as well. End-

diastolic and end-systolic TAP showed correlations with V_{min} only (r=0.56, P=0.05 and r=0.66, P=0.04, respectively). Only TAFS correlated with V_{min} (r=-0.45, P=0.05), other correlations between TA functional properties and RA volumes could not be detected. No correlations could be demonstrated between TAPSE and 3DSTE-derived TA dimensions and functional properties (TAFAC, TAFS) in cTOF patients.

Discussion

To the best of the authors' knowledge, this is the first time to examine 3DSTE-derived TA abnormalities in adult

Table 2 Comparison of 3D speckle-tracking echocardiography-derived TA morphological and functional parameters between adult patients with TOF and controls

Data	Controls (n=33)	All cTOF patients (n=24)	EtrTOF patients (n=12)	PcTOF patients (n=12)
Morphological parameters				
TAD-D (cm)	2.15±0.23	2.74±0.45*	2.77±0.52*	2.71±0.38*
TAD-D/BSA (cm/m ²)	1.18±0.16	1.54±0.31*	1.47±0.24*	1.61±0.37*
TAA-D (cm ²)	6.91±1.20	9.82±3.14*	9.86±3.76*	9.78±2.53*
TAA-D/BSA (cm/m ²)	3.78±0.74	5.51±1.70*	5.21±1.63*	5.81±1.79*
TAP-D (cm)	10.17±1.51	12.26±1.72*	12.15±2.11*	12.38±1.31*
TAP-D/BSA (cm/m ²)	5.58±1.01	6.90±1.30*	6.48±1.00*	7.33±1.45*
TAD-S (cm)	1.78±0.16	2.45±0.48*	2.48±0.56*	2.41±0.39*
TAD-S/BSA (cm/m ²)	0.98±0.11	1.38±0.31*	1.32±0.26*	1.43±0.35*
TAA-S (cm ²)	5.25±1.21	7.98±2.62*	8.16±3.20*	7.80±2.02*
TAA-S/BSA (cm/m ²)	2.87±0.69	4.48±1.43*	4.30±1.37*	4.66±1.53*
TAP-S (cm)	8.93±0.97	10.88±1.55*	10.78±1.90*	10.98±1.20*
TAP-S/BSA (cm/m ²)	4.91±0.78	6.12±1.19*	5.75±0.92*	6.50±1.34*
Functional parameters (%)				
TAFAC	24.08±16.72	18.72±6.99*	17.52±6.85*	19.93±7.21
TAFS	16.72±6.46	10.93±5.68*	10.65±6.09*	11.21±5.50*

*, P<0.05 vs. controls. 3D, three-dimensional TA, tricuspid annular; TOF, tetralogy of Fallot; cTOF, corrected tetralogy of Fallot; etrTOF, TOF-early total reconstruction; pcTOF, TOF-early palliation, late correction; TAD-D, end-diastolic tricuspid annular diameter; TAA-D, end-diastolic tricuspid annular area; TAP-D, end-diastolic tricuspid annular perimeter; TAD-S, end-systolic tricuspid annular diameter; TAA-S, end-systolic tricuspid annular area; TAP-S, end-systolic tricuspid annular perimeter; TAFAC, tricuspid annular fractional area change; TAFS, tricuspid annular fractional shortening.

cTOF patients and their relationship with RA volumes. Several disorders like cTOF itself may lead to FTR through TA dilation. In patients with atrial fibrillation, RA dilation were more important than RV dilation to determine TA dilation and subsequent FTR development. Minimum RA volume and TA area were directly correlated to FTR severity (14). Moreover, RA volume was found to be a major determinant of TA area, and RA enlargement is an important mechanism of TA dilation in FTR irrespective of the cardiac rhythm and RV loading conditions (15). In a recent 3DSTE study, detailed analysis showed increased RA volumes with reduced RA emptying fractions together with unchanged RA stroke volumes respecting the cardiac cycle in cTOF patients (5). In the present study, FTR was significantly common in cTOF patients with more pronounced presence in pcTOF cases. Both end-diastolic and end-systolic TA dimensions were found to be dilated in cTOF as compared to those of controls, and were accompanied with TA functional impairment.

No differences could be demonstrated, however, in TA morphological and functional properties according to the surgical procedure performed. Moreover, strong correlations could be demonstrated between RA volumes and TA dimensions in cTOF suggesting a determinative relationship between these parameters.

Old-fashioned MME and the most recent 3DSTE together allows complex spatial analysis of the TA movement thought the cardiac cycle. Vertical movement of the TA represented by TAPSE and decreased horizontal 'sphincter-like' TA motion represented by TAFAC and TAFS did not correlate with each other in cTOF in this study. These results could suggest complexity of deterioration of TA functions in cTOF, which requires further examinations on the right heart function.

According to the surgical procedures used for TOF corrections, beneficial results could be demonstrated in recent studies related to LV contractility represented by LV strains (16) and LV rotational mechanics (17) and MA

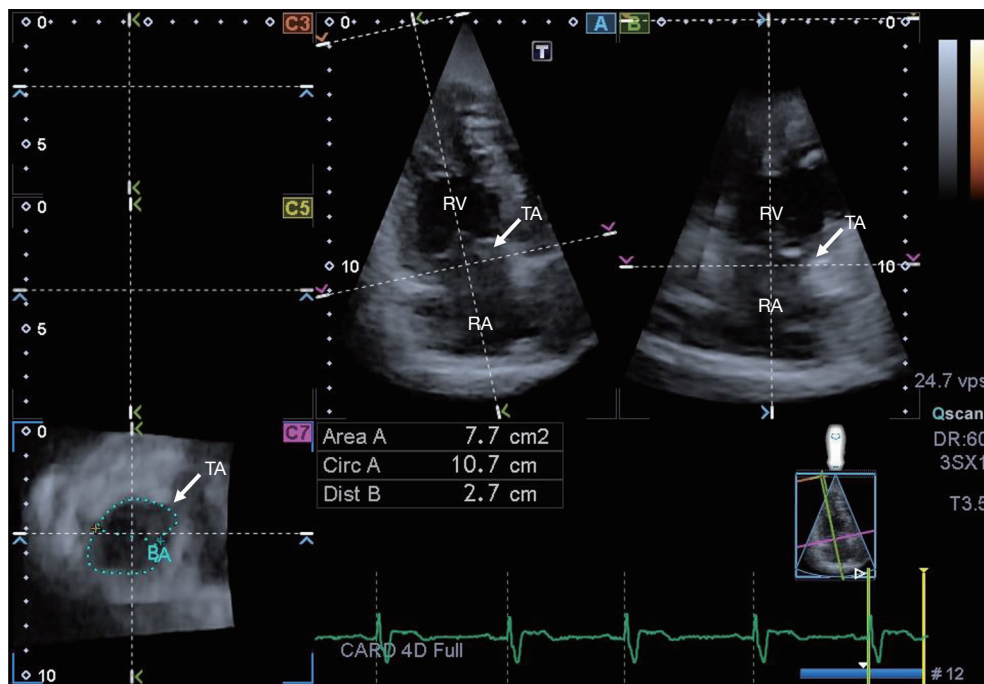

Figure 1 Images from a 3D echocardiographic full-volume dataset in a patient with repaired: (A) apical four-chamber view; (B) apical two-chamber view and a cross sectional view at the level of the tricuspid annulus; (C7) optimized on apical four- and two-chamber views. The arrow represents the TA plane on the long- (A,B) and short-axis (C7) images. 3D, three-dimensional; RA, right atrium; RV, right ventricle; TA, tricuspid annular.

morphology and function (18) in etrTOF patients compared to pcTOF patients. Similar findings could not be detected in TA parameters between the subgroups examined. These results could suggest fixed clinical situation on the right heart, but further studies are warranted to confirm our findings.

Limitation section

The following important limitations were present:

- (I) 2D echocardiography has higher temporal and spatial resolution than 3DSTE, which could affect the results;
- (II) Interchamber and atrio-ventricular interactions could affect TA function, more detailed analysis would have strengthened the results;
- (III) Although TOF has a prevalence of 3–6 per 10,000 births, only limited number (n=24) of adult patients with cTOF were involved into the present study, which could affect the results;
- (IV) The normal reference values of 3DSTE-derived TA parameters are not available in the literature at this moment.

Conclusions

TA is dilated in cTOF with reduced function in adult patients with cTOF. TA dilation is related to RA volumes. etrTOF and pcTOF patients have similar TA dimensions and TA functional properties.

Acknowledgments

Funding: None.

Footnote

Provenance and Peer Review: This article was commissioned by the Guest Editors (Yskert von Kodolitsch, Harald Kaemmerer, Koichiro Niwa) for the series “Current Management Aspects in Adult Congenital Heart Disease (ACHD): Part IV” published in *Cardiovascular Diagnosis and Therapy*. The article has undergone external peer review.

Reporting Checklist: The authors have completed the STROBE reporting checklist. Available at <https://dx.doi.org/10.21037/cdt-21-256>

[org/10.21037/cdt-21-256](https://doi.org/10.21037/cdt-21-256)

Data Sharing Statement: Available at <https://dx.doi.org/10.21037/cdt-21-256>

Conflict of Interest: All authors have completed the ICMJE uniform disclosure form (available at <https://dx.doi.org/10.21037/cdt-21-256>). The series “Current Management Aspects in Adult Congenital Heart Disease (ACHD): Part IV” was commissioned by the editorial office without any funding or sponsorship. The authors have no other conflicts of interest to declare.

Ethical Statement: the authors are accountable for all aspects of the work in ensuring that questions related to the accuracy or integrity of any part of the work are appropriately investigated and resolved. Informed consent was given by all cTOF patients and healthy controls. Institutional human research committee of the University of Szeged approved the study under the registration number 71/2011 (and updated versions). The study was conducted in accordance with the Declaration of Helsinki (as revised in 2013).

Open Access Statement: This is an Open Access article distributed in accordance with the Creative Commons Attribution-NonCommercial-NoDerivs 4.0 International License (CC BY-NC-ND 4.0), which permits the non-commercial replication and distribution of the article with the strict proviso that no changes or edits are made and the original work is properly cited (including links to both the formal publication through the relevant DOI and the license). See: <https://creativecommons.org/licenses/by-nc-nd/4.0/>.

References

- Bedair R, Iriart X. EDUCATIONAL SERIES IN CONGENITAL HEART DISEASE: Tetralogy of Fallot: diagnosis to long-term follow-up. *Echo Res Pract* 2019;6:R9-R23.
- Apitz C, Webb GD, Redington AN. Tetralogy of Fallot. *Lancet* 2009;374:1462-71.
- Al Habib HF, Jacobs JP, Mavroudis C, et al. Contemporary patterns of management of tetralogy of Fallot: data from the Society of Thoracic Surgeons Database. *Ann Thorac Surg* 2010;90:813-9; discussion 819-20.
- Yucel E, Bertrand PB, Churchill JL, et al. The tricuspid valve in review: anatomy, pathophysiology and echocardiographic assessment with focus on functional tricuspid regurgitation. *J Thorac Dis* 2020;12:2945-54.
- Nemes A, Havasi K, Domsik P, et al. Evaluation of right atrial dysfunction in patients with corrected tetralogy of Fallot using 3D speckle-tracking echocardiography. Insights from the CSONGRAD Registry and MAGYAR-Path Study. *Herz* 2015;40:980-8.
- Nemes A, Kalapos A, Domsik P, et al. Three-dimensional speckle-tracking echocardiography -- a further step in non-invasive three-dimensional cardiac imaging. *Orv Hetil* 2012;153:1570-7.
- Nemes A, Kovács Z, Kormányos Á, et al. The mitral annulus in lipedema: Insights from the three-dimensional speckle-tracking echocardiographic MAGYAR-Path Study. *Echocardiography* 2019;36:1482-91.
- Havasi K, Kalapos A, Berek K, et al. More than 50 years' experience in the treatment of patients with congenital heart disease at a Hungarian university hospital. *Orv Hetil* 2015;156:794-800.
- Lang RM, Badano LP, Mor-Avi V, et al. Recommendations for cardiac chamber quantification by echocardiography in adults: an update from the American Society of Echocardiography and the European Association of Cardiovascular Imaging. *Eur Heart J Cardiovasc Imaging* 2015;16:233-70.
- Aloia E, Cameli M, D'Ascenzi F, et al. TAPSE: An old but useful tool in different diseases. *Int J Cardiol* 2016;225:177-83.
- Rudski LG, Lai WW, Afilalo J, et al. Guidelines for the echocardiographic assessment of the right heart in adults: a report from the American Society of Echocardiography endorsed by the European Association of Echocardiography, a registered branch of the European Society of Cardiology, and the Canadian Society of Echocardiography. *J Am Soc Echocardiogr* 2010;23:685-713; quiz 786-8.
- Anwar AM, Soliman OI, Nemes A, et al. Value of assessment of tricuspid annulus: real-time three-dimensional echocardiography and magnetic resonance imaging. *Int J Cardiovasc Imaging* 2007;23:701-5.
- Nemes A, Kormányos Á, Domsik P, et al. Normal reference values of three-dimensional speckle-tracking echocardiography-derived right atrial volumes and volume-based functional properties in healthy adults (Insights from the MAGYAR-Healthy Study). *J Clin Ultrasound* 2020;48:263-8.
- Guta AC, Badano LP, Tomaselli M, et al. The

- 398 Pathophysiological Link between Right Atrial
 399 Remodeling and Functional Tricuspid Regurgitation in
 400 Patients with Atrial Fibrillation: A Three-Dimensional
 401 Echocardiography Study. *J Am Soc Echocardiogr*
 402 2021;34:585-594.e1.
- 403 15. Muraru D, Addetia K, Guta AC, et al. Right atrial
 404 volume is a major determinant of tricuspid annulus area
 405 in functional tricuspid regurgitation: a three-dimensional
 406 echocardiographic study. *Eur Heart J Cardiovasc Imaging*
 407 2021;22:660-9.
- 408 16. Rácz G, Kormányos Á, Domsik P, et al. Left ventricular
 409 strains correlate with aortic elastic properties in adult
 410 patients with corrected tetralogy of Fallot (Results from
 the CSONGRAD Registry and MAGYAR-Path Study). *411*
Cardiovasc Diagn Ther 2021;11:611-22. *412*
17. Nemes A, Rácz G, Kormányos Á, et al. Left ventricular
 413 rotational abnormalities in adult patients with corrected
 414 tetralogy of Fallot following different surgical procedures
 415 (Results from the CSONGRAD Registry and MAGYAR-
 416 Path Study). *Cardiovasc Diagn Ther* 2021;11:623-30. *417*
18. Nemes A, Kormányos Á, Havasi K, et al. Mitral annulus
 418 is enlarged and functionally impaired in adult patients
 419 with repaired tetralogy of Fallot as assessed by three-
 420 dimensional speckle-tracking echocardiography-results
 421 from the CSONGRAD Registry and MAGYAR-Path
 422 Study. *Cardiovasc Diagn Ther* 2019;9:S221-7. *423*

Cite this article as: Nemes A, Rácz G, Kormányos Á, Ambrus N, Havasi K. Tricuspid annular abnormalities following different surgical strategies in adults with corrected tetralogy of Fallot (results from the CSONGRAD Registry and MAGYAR-Path Study). *Cardiovasc Diagn Ther* 2021. doi: 10.21037/cdt-21-256