



Canadian Journal of Cardiology 34 (2018) 1264-1274

Clinical Research

Prevalence and Outcomes of Percutaneous Coronary Interventions for Ostial Chronic Total Occlusions: Insights From a Multicenter Chronic Total Occlusion Registry

Peter Tajti, MD,^{a,b} M. Nicholas Burke, MD,^a Dimitri Karmpaliotis, MD, PhD,^c Khaldoon Alaswad, MD,^d Farouc A. Jaffer, MD, PhD,^e Robert W. Yeh, MD,^f Mitul Patel, MD,^g Ehtisham Mahmud, MD,^g James W. Choi, MD,^h Anthony H. Doing, MD,ⁱ Phil Datilo, MD,ⁱ Catalin Toma, MD,^j A.J. Conrad Smith, MD,^j Barry Uretsky, MD,^k Elizabeth Holper, MD,¹ Santiago Garcia, MD,^m Oleg Krestyaninov, MD,ⁿ Dimitrii Khelimskii, MD,ⁿ Michalis Koutouzis, MD,^o Ioannis Tsiafoutis, MD,^o Jeffrey W. Moses, MD,^c Nicholas J. Lembo, MD,^c Manish Parikh, MD,^d Ajay J. Kirtane, MD,^d Ziad A. Ali, MD,^c Darshan Doshi, MD,^c Wissam Jaber, MD,^p Habib Samady, MD,^p Bavana V. Rangan, BDS, MPH,^q Iosif Xenogiannis, MD,^a Imre Ungi, MD, PhD,^b Subhash Banerjee, MD,^q and Emmanouil S. Brilakis, MD, PhD^a

^a Minneapolis Heart Institute, Abbott Northwestern Hospital, Minneapolis, Minnesota, USA; ^b University of Szeged, Division of Invasive Cardiology, Department of Second Internal Medicine and Cardiology Center, Szeged, Hungary; ^c Columbia University, New York, New York, USA; ^d Henry Ford Hospital, Detroit, Michigan, USA; ^c Massachusetts General Hospital, Boston, Massachusetts, USA; ^f Beth Israel Deaconess Medical Center, Boston, Massachusetts, USA; ^g VA San Diego Healthcare System and University of California San Diego, La Jolla, California, USA; ^h Baylor Heart and Vascular Hospital, Detroit, Julia, California, USA; ^h Baylor Heart and Vascular Hospital, Dallas, Texas, USA; ⁱ Medical Center of the Rockies, Loveland, Colorado, USA; ^j University of Pittsburgh Medical Center, Pittsburgh, Pennsylvania, USA; ^k VA Central Arkansas Healthcare System, Little Rock, Arkansas, USA; ^l The Heart Hospital Baylor Plano, Plano, Texas, USA; ^m VA Minneapolis Healthcare System and University of Minnesota, Minneapolis, Minnesota, USA; ^a Meshalkin Siberian Federal Biomedical Research Center, Ministry of Health of Russian Federation, Novosibirsk, Russian Federation; ^o Korgialeneio-Benakeio Hellenic Red Cross General Hospital of Athens, Athens, Greece; ^p Emory University Hospital Midtown, Atlanta, Georgia, USA; ^q VA North Texas Health Care System and University of Texas Southwestern Medical Center, Dallas, Texas, USA

See editorial by Azzalini, pages 1240–1243 of this issue.

ABSTRACT

Background: Ostial chronic total occlusions (CTOs) can be challenging to recanalize.

Methods: We sought to examine the prevalence, angiographic presentation, and procedural outcomes of ostial (side-branch ostial and aorto-ostial) CTOs among 1000 CTO percutaneous coronary interventions (PCIs) performed in 971 patients between 2015 and 2017 at 14 centres in the US, Europe, and Russia.

Results: Ostial CTOs represented 16.9% of all CTO PCIs: 9.6% were aorto-ostial, and 7.3% were side-branch ostial occlusions. Compared with nonostial CTOs, ostial CTOs were longer (44 \pm 33 vs 29 \pm 19 mm,

Received for publication May 2, 2018. Accepted July 19, 2018.

E-mail: esbrilakis@gmail.com

See page 1273 for disclosure information.

RÉSUMÉ

Contexte : Il peut être difficile de recanaliser les occlusions totales chroniques (OTC) ostiales.

Méthodologie : Nous avons cherché à examiner la prévalence, la présentation à l'angiographie et les résultats du traitement des OTC ostiales (aorto-ostiales et ostiales des branches latérales) chez 971 patients qui avaient subi au total 1000 interventions coronariennes percutanées (ICP) visant à traiter des OTC entre 2015 et 2017 dans 14 centres aux États-Unis, en Europe et en Russie.

Résultats : Au total, 16,9 % de toutes les ICP visant à traiter une OTC ont été réalisées chez des patients présentant une OTC ostiale : dans

Ostial lesions can be challenging to treat owing to difficulties with vessel engagement (for aorto-ostial lesions), proximal cap ambiguity with flush/stumpless occlusions, and tedious equipment delivery due to poor guide catheter support. Adequate coverage of the vessel ostium and re-engaging the vessel after stenting can also be challenging.¹⁻³ Similar

Corresponding author: Dr Emmanouil S. Brilakis, Minneapolis Heart Institute, 920 E 28th Street #300, Minneapolis, Minnesota 55407, USA. Tel.:1-612-863-3900; fax: 1-612-863-6441.

P < 0.001) and more likely to have proximal-cap ambiguity (55% vs 33%, P < 0.001), moderate/severe calcification (67% vs 45%, P < 0.001), a diffusely diseased distal vessel (41% vs 26%, P < 0.001), interventional collaterals (64% vs 53%, P = 0.012), and previous coronary artery bypass graft surgery (CABG) (51% vs 27%, P < 0.001). The retrograde approach was used more often in ostial CTOs (54% vs 29%, P < 0.001) and was more often the final successful crossing strategy (30% vs 18%, P = 0.003). Technical (81% vs 84%, P = 0.280), and procedural (77% vs 83%, P = 0.112) success rates and the incidence of in-hospital major complication were similar (4.8% vs 2.2%, P = 0.108), yet in-hospital mortality (3.0% vs 0.5%, P = 0.010) and stroke (1.2% vs 0.0%, P = 0.030) were higher in the ostial CTO PCI group. In multivariable analysis, ostial CTO location was not independently associated with higher risk for in-hospital major complications (adjusted odds ratio 1.27, 95% confidence intervals 0.37 to 4.51, P = 0.694).

Conclusions: Ostial CTOs can be recanalized with similar rates of success as nonostial CTOs but are more complex, more likely to require retrograde crossing and may be associated with numerically higher risk for major in-hospital complications.

problems can be encountered in the treatment of ostial chronic total occlusions (CTOs), with ostial occlusion being included in some CTO percutaneous coronary intervention (PCI) planning scores.^{4,5} Some aorto-ostial CTOs, such as flush occlusions, may only be approachable using retrograde crossing (Fig. 1), and they often require creative selection of equipment, techniques⁶⁻¹³ and imaging.¹⁴⁻¹⁷ We examined a contemporary multicentre CTO PCI registry to determine the clinical and angiographic characteristics and procedural outcomes of ostial CTO PCI.

Material and Methods

We analyzed the clinical, angiographic, and procedural characteristics of 1000 consecutive CTO PCIs performed in 971 patients enrolled in the PROGRESS CTO (**Pros**pective **G**lobal **Re**gistry for the **S**tudy of **C**hronic **T**otal **O**cclusion Intervention [NCT02061436]) registry between 2015 and 2017 at 14 centres in the US, Europe, and Russia. Some centres only enrolled patients during part of the study period due to participation in other studies. The study was approved by the institutional review board of each centre.

Definitions

Coronary CTOs were defined as coronary lesions with thrombolysis in myocardial infarction (TIMI) grade 0 flow of at least 3 months' duration. Estimation of the duration of occlusion was clinical, based on the first onset of angina, history of MI in the target vessel territory, or comparison with a previous 9.6 % des cas, l'occlusion était aorto-ostiale, et dans 7,3 % des cas, il s'agissait d'une occlusion ostiale des branches latérales. Comparativement aux OTC non ostiales, les OTC ostiales étaient plus longues (44 \pm 33 mm vs 29 \pm 19 mm, p < 0.001) et plus susceptibles d'être associées à une chape proximale mal définie (55 % vs 33 %, p < 0.001), à une calcification modérée ou sévère (67 % vs 45 %, p < 0,001), à une atteinte diffuse du vaisseau distal (41 % vs 26 %, p < 0,001), à des collatérales accessibles pendant l'intervention (64 % vs 53 %, p = 0.012), et à des antécédents de pontage aortocoronarien (51 % vs 27 %, p < 0,001). La voie rétrograde était empruntée plus fréquemment dans les cas d'OTC ostiales (54 % vs 29 %, p < 0,001) et se révélait plus souvent la stratégie de pénétration la plus fructueuse (30 % vs 18 %, p = 0,003). Les taux de réussite de la technique (81 % vs 84 %, p = 0,280) et de l'intervention (77 % vs 83 %, p = 0,112), et l'incidence de complications majeures à l'hôpital (4,8 % vs 2,2 %, p = 0,108) ont été similaires dans les deux groupes, mais le taux de mortalité à l'hôpital (3,0 % vs 0,5 %, p = 0,010) et le taux d'accidents vasculaires cérébraux (1,2 % vs 0,0 %, p = 0,030) ont été plus élevés dans le groupe de patients ayant subi une ICP pour traiter une OTC ostiale. Dans le cadre de l'analyse multivariable, le siège de l'OTC ostiale n'était pas associé de façon indépendante à un risque accru de complications majeures à l'hôpital (rapport de cotes ajusté = 1,27; intervalle de confiance à 95 % : 0,37 à 4,51; p = 0,694).

Conclusions : Il est possible de recanaliser les OTC ostiales en conservant un taux de réussite similaire à celui des recanalisations d'OTC non ostiales; toutefois, la recanalisation d'une OTC ostiale est plus complexe et plus susceptible d'exiger une pénétration de l'occlusion par voie rétrograde, et pourrait être associée à un risque de complications majeures à l'hôpital numériquement supérieur à celui de la recanalisation d'une OTC non ostiale.

angiogram. Calcification was assessed by angiography as mild (spots), moderate (involving $\leq 50\%$ of the reference lesion diameter), or severe (involving > 50% of the reference lesion diameter). Moderate proximal vessel tortuosity was defined as the presence of at least 2 bends $> 70^\circ$ or 1 bend $> 90^\circ$ and severe tortuosity as 2 bends $> 90^\circ$ or 1 bend $> 120^\circ$ in the CTO vessel. Blunt or no stump was defined as lack of tapering or lack of a funnel shape at the proximal cap. Interventional collaterals were defined as collaterals considered amenable to crossing by a guidewire and a microcatheter by the operator.

CTO was defined as ostial lesion if the location of the proximal cap was within 5 mm of the aortocoronary ostium (aorto-ostial) or a side branch occlusion cap was within 5 mm of the main branch ostium (side branch-ostial). A procedure was defined as "retrograde" if an attempt was made to cross the lesion through a collateral vessel or bypass graft supplying the target vessel distal to the lesion; if not, the procedure was classified as "antegrade-only." Antegrade dissection/re-entry was defined as antegrade PCI during which a guidewire was intentionally introduced into the subintimal space proximal to the lesion or re-entry into the distal true lumen was attempted following intentional or inadvertent subintimal guidewire crossing.

Technical success was defined as successful CTO revascularization with achievement of < 30% residual diameter stenosis within the treated segment and restoration of TIMI grade 3 antegrade flow. Procedural success was defined as the achievement of technical success without any in-hospital complications. In-hospital major adverse cardiac events

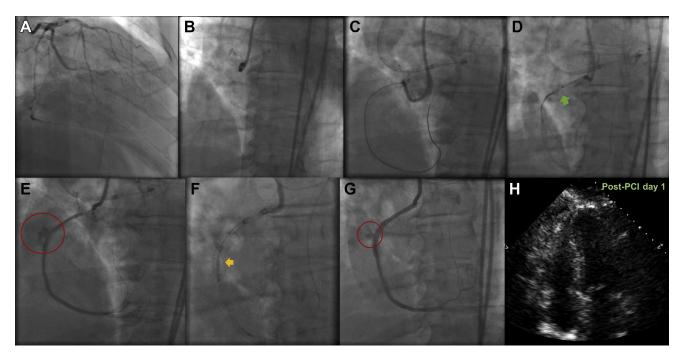

Figure 1. Challenging retrograde recanalization of an aorto-ostial right coronary artery chronic total occlusion via a septal collateral using the GuideLiner reverse-controlled antegrade and retrograde subintimal tracking (reverse CART) technique. (**A**, **B**) Ostial RCA CTO PCI with amenable collaterals (septal and epicardial) for the retrograde approach. (**C**, **D**) Successful wire crossing with initial retrograde approach using septal collateral, wire re-entry facilitated by the GuideLiner reverse CART technique (**green arrow**). (**E**) Ellis 2 extravasation after balloon rupture in balloon undilatable CTO. (**F**) Prolonged balloon inflation and multiple GuideLiner assisted covered stent deployment (**yellow arrow**) were performed. (**G**) Continued contrast extravasation was observed on coronary angiography, but the patient did not have any electrocardiographic and hemodynamics instability and no pericardial effusion on echocardiography. (**H**) Postprocedural (Day 1) echocardiography showed no pericardial effusion. The patient was discharged on post-PCI Day 2 in stable condition. CART, controlled antegrade and retrograde subintimal tracking; CTO, chronic total occlusion; PCI, percutaneous coronary intervention; RCA, right coronary artery.

(MACE) included any of the following adverse events prior to hospital discharge: death, myocardial infarction, recurrent symptoms requiring urgent repeat target vessel revascularization with PCI or coronary artery bypass graft surgery (CABG), tamponade requiring either pericardiocentesis or surgery, and stroke. MI was defined using the Third Universal Definition of Myocardial Infarction (type 4a MI).¹⁸ Major bleeding was defined as bleeding causing reduction in hemoglobin > 3 g/dL or bleeding requiring transfusion or surgical intervention. The Japanese CTO (J-CTO) score was calculated as described by Morino et al.,¹⁹ the PROGRESS CTO score as described by Christopoulos et al.,²⁰ and the PROGRESS CTO Complications score as described by Danek et al.²¹

Statistical analysis

Categorical variables were expressed as percentages and were compared using Pearson's χ^2 test or Fisher's exact test. Continuous variables were presented as mean \pm standard deviation or median (interquartile range [IQR]) unless otherwise specified and were compared using the Student's *t*-test and 1-way analysis of variance (ANOVA) for normally distributed variables and the Wilcoxon rank-sum test, or the Kruskal-Wallis test for nonparametric continuous variables, as appropriate. Multivariable logistic regression with stepwise backward elimination was used to examine the association between ostial CTO location and procedural outcomes (procedural success and in-hospital MACE). Variables with significant univariable association (P < 0.1) were entered into the models. All statistical analyses were performed with JMP 13.0 (SAS Institute, Cary, North Carolina). A 2-sided *P* value of 0.05 was considered statistically significant.

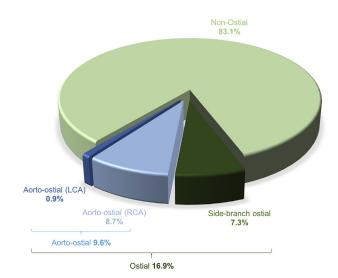

Figure 2. Distribution of aorto-ostial, side-branch ostial, and nonostial CTO lesions. CTO, chronic total occlusion; LCA, left coronary artery; RCA, right coronary artery.

Table 1. Clinical characteristics of the study patients, classified according to ostial location of the chronic total occlusion

	Ostial CTOs	Nonostial CTOs	
Clinical characteristics	(n = 168)	(n = 803)	P value
Age (years)*	65.6 ± 9.5	63.5 ± 9.7	0.010
Men	86.1% (142)	85.1% (677)	0.739
BMI (kg/m ²)*	30.2 ± 6.2	30.8 ± 6.0	0.303
Smoking (current)	22.5% (36)	25.5% (199)	0.432
Diabetes	52.7% (87)	37.9% (300)	< 0.001
Dyslipidemia	97.6% (161)	87.3% (691)	< 0.001
Hypertension	93.3% (154)	90.3% (715)	0.217
Family history of CAD	43.3% (55)	34.0% (234)	0.043
CAD presentation			< 0.001
 Stable angina 	58.1% (93)	68.7% (527)	
• ACS	37.5% (60)	23.1% (177)	
• Other	4.4% (7)	8.2% (63)	
Previous MI	57.5% (92)	48.9% (375)	0.048
Previous congestive heart	32.1% (50)	35.1% (272)	0.466
failure			
Previous valve surgery or	4.4% (7)	2.1% (16)	0.082
procedure			
Previous CABG	50.9% (82)	27.4% (214)	< 0.001
Previous PCI	71.9% (115)	59.7% (472)	0.004
Baseline creatinine (mg/dL) [†]	1.1 (0.9, 1.3)	1.0 (0.9, 1.2)	0.542
Cerebrovascular disease	12.4% (20)	12.6% (99)	0.943
Peripheral artery disease	17.4% (28)	12.3% (96)	0.083
Anemia [‡]	36.2% (42)	21.9% (121)	0.001
Chronic lung disease	17.5% (28)	14.4% (113)	0.318
Left ventricular EF (%) [†]	49 (40, 58)	52 (43, 60)	0.008
Medications			
Long-acting nitrates	49.7% (78)	37.2% (282)	0.003
β-Blockers	92.0% (150)	85.7% (667)	0.031
Calcium channel blockers	23.9% (38)	25.2% (189)	0.731
Ranolazine	26.0% (40)	15.2% (113)	0.001
Antianginal therapy at maximal tolerated dose	80.2% (89)	49.6% (271)	< 0.001

Other includes asymptomatic patients, and patients with atypical angina symptoms. Bold indicates significant values.

BMI, body mass index; CABG, coronary artery bypass graft; CAD, coronary artery disease; CCS, Canadian Cardiovascular Society; CVD, cerebrovascular disease; EF, ejection fraction; MI, myocardial infarction; PCI, percutaneous coronary intervention; PAD, peripheral arterial disease.

* Mean \pm standard deviation.

[†] median (interquartile range).

[‡]Preprocedural hematocrit <39% for men and <36% for women.

Results

Of the 1000 CTO PCIs attempted in 971 patients, 169 lesions (16.9%) in 168 patients were ostial CTOs (16.9% of total patients): 9.6% (n = 96) were aorto-ostial CTOs, and 7.3% (n = 72) were side-branch ostial CTOs (Fig. 2). One patient underwent PCI for 2 ostial CTOs during the same procedure (both side-branch ostial CTOs), and 9 patients underwent PCI attempt of 1 ostial CTO (7 side-branch ostial, 2 aorto-ostial) and 1 nonostial CTO during the same PCI.

Clinical characteristics

Compared with patients without ostial CTOs, patients who had at least 1 ostial CTO were older, had more coronary disease risk factors (diabetes mellitus, dyslipidemia, family history of coronary artery disease [CAD]), and were more likely to have history of previous MI, CABG, PCI, anemia, and lower left ventricular ejection fraction (LVEF) (Table 1). Patients with ostial CTOs presented more often with an acute coronary syndrome (ACS) (37.5% vs 23.1%, P < 0.001).

 Table 2. Angiographic characteristics of the study lesions classified according to CTO location

Angiographic	Ostial CTOs	Nonostial CTOs	
characteristics	(n = 169)	(n = 831)	P value
Target vessel			< 0.001
• RCA	59.9% (100)	53.6% (442)	
• LAD	13.8% (23)	24.2% (200)	
• LCX	19.2% (32)	21.3% (174)	
• LM	3.6% (6)	0.0% (0)	
• Other*	3.6% (6)	1.0% (12)	
Bypassed target vessel	36.5% (57)	18.6% (146)	< 0.001
CTO length (mm) [†]	43.7 ± 33.4	28.7 ± 19.2	< 0.001
Vessel diameter (mm) [†]	3.0 ± 0.5	2.9 ± 0.5	< 0.001
Occlusion duration (months) [‡]	14.0 (5.3, 44.5)	12.5 (6.0, 38.8)	0.848
Proximal cap ambiguity	54.7% (87)	33.0% (263)	< 0.001
Side branch at proximal	54.4% (87)	53.0% (424)	0.750
cap			
Blunt stump/no stump	73.9% (119)	50.6% (411)	< 0.001
Interventional collaterals	64.2% (102)	53.3% (423)	0.012
Collateral filling			0.030
 Contralateral 	59.3% (96)	46.9% (381)	
 Ipsilateral 	16.1% (26)	23.0% (187)	
 Contralateral and ipsilateral 	21.6% (35)	27.3% (222)	
• None	3.1% (5)	2.7% (22)	
Rentrop $2 \leq$ filling grade	76.8% (53)	84.4% (372)	0.118
Adequate distal landing	58.8% (94)	73.9% (598)	< 0.001
Moderate/severe calcification	67.1% (106)	44.8% (355)	< 0.001
Moderate/severe tortuosity	49.4% (79)	31.2% (245)	< 0.001
In-stent restenosis	22.2% (35)	16.1% (128)	0.064
Previously failed CTO PCI		20.8% (169)	0.151
J-CTO score [†]	3.2 ± 1.1	2.3 ± 1.4	< 0.001
PROGRESS CTO score [†]	1.6 ± 1.2	1.3 ± 1.0	0.004
PROGRESS CTO complication score [†]	3.7 ± 1.8	2.7 ± 1.9	< 0.001

Bold indicates significant values.

CTO, chronic total occlusion; J, Japan; LAD, left anterior descending artery; LCX, left circumflex artery; LM, left main segment; PCI, percutaneous coronary intervention; PROGRESS, **Pro**spective **G**lobal **Re**gistry for the **Study of Chronic Total Occlusion Intervention**; RCA, right coronary artery.

*Other includes diagonal and ramus branches.

 † Mean \pm standard deviation.

[‡]Median (interquartile range).

Angiographic characteristics

The distribution of target vessel in ostial and nonostial CTOs is presented in Table 2. Ostial lesions were longer, larger in diameter, more frequently had an ambiguous proximal cap, were more often previously bypassed, were more likely to have interventional collaterals (mostly contralateral), and were less likely to have good-quality distal landing zone. Ostial CTOs had higher J-CTO and PROGRESS CTO scores.

Technical characteristics and the hybrid approach

The technical characteristics and application of the hybrid approach are shown in Table 3. Bilateral injection was used more often in the ostial group (75.0% vs 66.5%, P = 0.036), as was use of femoral access (86.4% vs 73.4%, P < 0.001) and use of at least 2 femoral access sites (52.7%, vs 33.5%, P < 0.001), whereas the frequency of radial access was similar in the 2 groups (45.0% vs 53.0%, P = 0.059).

	Ostial CTOs Nonostial CTOs			
Technical characteristics	(n = 169)	(n = 831)	P value	
Dual injection	75.0% (120)	66.5% (506)	0.036	
Crossing strategies used				
• AWE	76.9% (130)	88.6% (736)	< 0.001	
• ADR	32.0% (54)	29.2% (243)	0.482	
 Retrograde 	54.4% (92)	28.5% (237)	< 0.001	
First crossing strategy			< 0.001	
• AWE	68.6% (116)	84.4% (700)		
• ADR	3.6% (6)	6.4% (53)		
 Retrograde 	27.8% (47)	9.2% (76)		
Final crossing strategy			0.003	
• AWE	38.3% (64)	51.2% (424)		
• ADR	15.0% (25)	16.9% (140)		
 Retrograde 	29.9% (50)	18.0% (149)		
• None	16.8% (28)	14.0% (116)		
Balloon uncrossable	17.7% (25)	10.3% (72)	0.012	
Balloon undilatable	18.5% (19)	9.5% (54)	0.007	
IVUS use	49.0% (72)	31.0% (231)	< 0.001	
 Proximal cap 	5.9% (10)	2.5% (21)	0.020	
ambiguity (IVUS- guided				
antegrade puncture)				
Guidewiring	8.3% (14)	5.8% (48)	0.218	
• Stent sizing	25.4% (43)	14.1% (117)	< 0.001	
• Stent optimization	21.3% (36)	14.8% (123)	0.035	
• IVUS-guided reverse	1.2% (2)	1.1% (9)	0.909	
CART				
• Other*	5.9% (10)	2.5% (21)	0.020	
Access site	2.2.0 (20)	()		
Femoral access	86.4% (146)	73.4% (610)	< 0.001	
Bifemoral access	52.7% (89)	33.5% (278)	< 0.001	
Radial access	45.0% (76)	53.0% (440)	0.059	
Biradial access	16.0% (27)	16.4% (136)	0.900	

Table 3. Technical characteristics of the study procedures classified according to CTO location

Bold indicates significant values.

ADR, antegrade dissection re-entry; AWE, antegrade wire escalation; CART, controlled antegrade and retrograde subintimal tracking; IVUS, intravascular ultrasound; OCT, optical coherence tomography.

* Other includes: guide wiring (n = 14); ostial stent coverage (n = 6); evaluate extension of subintimal tracking (n = 4); in-stent CTO occlusion (n = 4); distal cap ambiguity (n = 2); assessment of dissection (n = 2); reduce contrast volume (n = 1).

Antegrade wire escalation was the most commonly used technique (86.6%); however, the retrograde approach was more frequently used in ostial CTOs (54.4% vs 28.5%, P < 0.001), while the frequency of antegrade dissection re-entry technique was similar (32.0% vs 29.2%, P = 0.482). The retrograde technique was more commonly selected as the initial approach in the ostial CTO group (27.8% vs 9.2%, P < 0.001), while antegrade dissection re-entry was rarely the initial approach in both ostial (3.6%) and nonostial (6.4%)CTO lesions. Retrograde techniques were used more commonly in ostial CTOs (Fig. 3), although antegrade wire escalation was overall the most common successful crossing strategy (38.3% in ostial CTOs vs 51.2% for nonostial CTOs, P < 0.001). Initial CTO crossing success was significantly lower in the ostial group (46.8% vs 56.2%. P = 0.025). In 4.7%, the procedure was stopped after failure of the first attempt, whereas in the remaining 48.5% of the cases with ostial CTO lesions, successful recanalization was achieved in 70.7%, resulting in 81.0% overall technical success. Antegrade wire escalation was the most frequent successful crossing strategy overall (47.1%). Retrograde crossing, however, was more frequently the successful approach in the ostial PCI group (29.9% vs 18.0%, P = 0.003). Dual lumen microcathers were used in 16 cases in the current cohort: 14 (1.8%) in nonostial lesions, 1 (1.0%) in an aorto-ostial lesion, and 1 (1.4%) in a side-branch ostial lesion (P = 0.839).

Ostial CTOs were also more likely to be balloon uncrossable and undilatable (17.7% vs 10.3%, P = 0.012; and 18.5% vs 9.5%, P = 0.007, respectively). Intravascular ultrasound (IVUS) was more commonly used in ostial CTO PCIs (49.0% vs 31.0%, P < 0.001), for stent sizing (25.4%), stent optimization (21.3%), guidewiring (8.3%), and to overcome proximal-cap ambiguity (5.9%).

Procedural outcomes

The overall procedural outcomes are presented in Table 4 and Supplemental Figure S1. Technical and procedural

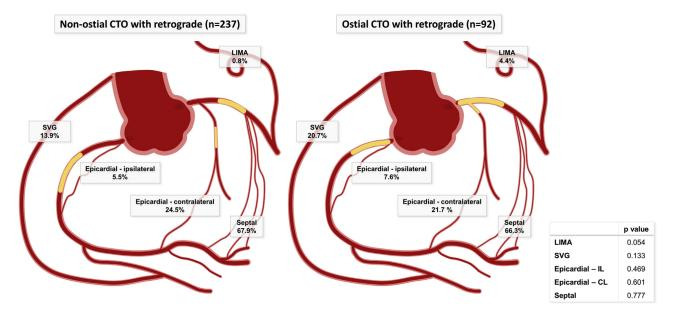

Figure 3. Distribution of collateral channel use during the retrograde approach in ostial and nonostial CTO lesions. CL, contralateral; CTO, chronic total occlusion; IL, ipsilateral; LIMA, left internal mammary artery; SVG, saphenous venous graft.

Table 4.	Procedural characteristics of the study interventions	3
classified	according to the location of the target lesion	

	O : I C TC	N :LOTO	
D 1 1 .	Ostial CTOs	Nonostial CTOs	ומ
Procedural outcomes	(n = 168)	(n = 803)	P value
Procedural success	77.4% (130)	82.6% (660)	0.112
Technical success*	80.5% (137)	83.9% (697)	0.280
LVAD use	15.4% (25)	5.3% (41)	< 0.001
 Prophylactic 	11.3% (19)	4.1% (33)	< 0.001
• Urgent	3.6% (6)	0.9% (7)	0.015
LVAD device used			
 Intra-aortic 	1.8% (3)	0.5% (4)	0.104
balloon pump			
• Impella 2.5	0.6% (1)	0.5% (4)	1.000
 Impella 5.0 	0.0% (0)	0.0% (0)	-
 Impella CP 	9.5% (16)	2.4% (19)	< 0.001
 Tandem Heart 	1.8% (3)	1.4% (11)	0.720
 HeartMate PHP 	0.0% (0)	0.0% (0)	-
 VA-ECMO 	0.6% (1)	0.1% (1)	0.316
Procedure time (min) [†]	172 (110, 248)	115 (71, 180)	< 0.001
Contrast volume (mL) [†]	250 (199, 344)	255 (190, 340)	0.873
Patient AK dose	3.1 (2.2, 4.6)	2.8 (1.7, 4.0)	0.017
(Gray) [†]		,	
Fluoroscopy time	71.2 (37.8, 104.5)	40.5 (24.3, 67.5)	< 0.001
(min) [†]	· · · ,	,	
In-hospital MACE	4.8% (8)	2.2% (18)	0.108
• Death	3.0% (5)	0.5% (4)	0.010
• Acute MI	1.2% (2)	0.5% (4)	0.278
 Stroke 	1.2% (2)	0.0% (0)	0.030
• Re-PCI	0.0% (0)	0.3% (2)	1.000
• Re-CABG	0.0% (0)	0.4% (3)	1.000
 Tamponade 	1.2% (2)	1.3% (10)	1.000
requiring			
pericardiocentesis			
 Perforation 	5.4% (9)	3.2% (26)	0.180
 Vascular access 	2.4% (4)	0.9% (7)	0.106
complication			
 Acute kidney 	0.0% (0)	0.4% (3)	1.000
injury			
Bleeding	2.4% (4)	1.1% (9)	0.257
 Aortocoronary 	0.6% (1)	0.1% (1)	0.316
dissection			
Donor vessel	1.8% (3)	1.1% (9)	0.460
dissection/			
thrombosis			

Bold indicates significant values.

AK, air kerma; CABG, coronary artery bypass graft; CTO, chronic total occlusion; LVAD, left ventricular assist device; MACE, major adverse cardiac event; MI, myocardial infraction; PCI, percutaneous coronary intervention; VA-ECMO, veno-arterial extracorporeal membrane oxygenation.

*Technical success is calculated on a per lesion base.

[†]Median (interquartile range).

success rates were 80.5% and 77.4%, respectively, in patients with ostial lesions, and were not statistically different from patients who underwent PCI for nonostial CTOs (83.9% and 82.6%, P = 0.280 and P = 0.112). Ostial CTO PCIs required longer procedures (172 [IQR 110-248] min vs 115 [IQR 71-180] min, P < 0.001) and fluoroscopy (71.2 [IQR 37.8-104.5] min vs 40.5 [IQR 24.3-67.5] min, P < 0.001) time, higher air kerma radiation dose (3.1 [IQR 2.2-4.6] Gray vs 2.8 [IQR 1.7-4.0] Gray, P = 0.017), but similar contrast volume (250 [IQR 199-344] mL vs 255 [IQR 190-340] mL, P = 0.873) mL. Mechanical circulatory support (MCS) was more commonly used in ostial CTO PCIs (15.4% vs 5.3%, P < 0.001), either prophylactically (11.3% vs 4.1%, P < 0.001) or urgently (3.6% vs 0.9%, P = 0.015). The most commonly used MCS device was the Impella CP (Abiomed,

Inc., Danvers, Massachusetts) (6.1% overall) that was used in 9.5% of patients with ostial CTOs vs 2.4% of patients without ostial CTOs (P < 0.001).

The incidence of in-hospital MACE was 2.7% overall (26 patients) and was numerically higher in patients with ostial CTOs (4.8% vs 2.2%, P = 0.108) (Table 4). PCI of ostial CTOs was associated with significantly higher in-hospital mortality (3.0% vs 0.5%, P = 0.010) and stroke (1.2% vs 0.0%, P = 0.03). In the ostial group (2 aorto-ostial, 3 sidebranch ostial), 5 patients died during their hospital stays, and 2 patients had procedure-related strokes (both in the aortoostial group). Detailed descriptions of the hospital course of patients who died or had strokes are summarized in Table 5. There were no significant differences in the incidence of vascular access complications (2.4% vs 0.9%, P = 0.106), aortocoronary dissection (0.6% vs 0.1%, P = 0.316), or donor vessel dissection/thrombosis (1.8% vs 1.1%, P = 0.460). Two patients had aortocoronary dissection: 1 patient had ostial right coronary artery (RCA) CTO that had been crossed antegradely and stented without the need of further treatment; the other patient had failed retrograde mid-RCA PCI with aortocoronary dissection requiring no additional treatment.

On multivariable analysis (Fig. 4), ostial CTO location was not associated independently with higher in-hospital MACE (odds ratio [OR] 1.29, confidence interval [CI], 95% 0.37-4.51, P = 0.694) (Fig. 4A). In addition, ostial location was not an independent predictor of procedural success (OR 1.27, CI 95%, 0.59-2.75, P = 0.694), whereas proximal-cap ambiguity (OR 0.45, CI 95%, 0.25-0.80, P = 0.007), bifurcation at distal cap (OR 0.47, CI 95%, 0.26-0.85, P = 0.012), and interventional collaterals (OR 1.95, CI 95%, 1.09-3.49, P = 0.025) were independent predictors of procedural success (Fig. 4B).

The overall technical and procedural rates of success of ostial CTOs in which the retrograde approach was used (75.0% and 70.3%, respectively) were comparable with nonostial retrograde CTO PCIs (78.9% vs 75.3%, P = 0.445and P = 0.358) with similar in-hospital MACE rates (5.5% vs 4.7%, P = 0.0773). Use of the retrograde approach was associated with higher incidence of in-hospital MACE compared with antegrade-only cases (4.9% vs 1.6%, P = 0.002) in the overall cohort. Comparing retrograde cases in the ostial (n = 92, 54.4%) and nonostial (n = 237, 28.5%)group, the distribution of collateral channel use are presented in Figure 3. There were no differences in use of crossing techniques and procedural outcomes between the 2 groups (Supplemental Table S1). However, PCI of ostial CTOs required longer fluoroscopy (93.0 [IQR 66.0-122.7] min vs 77.8 [IQR 60.4-100.8] min, P = 0.007) and procedural (227 [IQR 160-300] min vs 193 [IQR 143-253] min, P = 0.012) time.

The procedural outcomes in aorto-ostial and side-branch ostial CTO PCIs are summarized in Table 6. Use of the retrograde approach was more common in the aorto-ostial CTO group (66.7% vs 38.4% and 28.5%, P < 0.001) compared with side-branch ostial and nonostial CTOs, and was more commonly the final successful crossing strategy (41.1% vs 15.3% and 18.0%, P < 0.001). PCI of aorto-ostial CTOs was associated with similarly high technical (81.3% vs 79.5% and 83.9%, P = 0.531) and procedural success

Patient number	CAD presentation	Target vessel	Lesion type	Technical success	Crossing strategy	LVAD use	Comments
Death 1	Stable angina	RCA	Aorto-ostial	Yes	Retrograde	Yes	CTO lesion crossed with reverse CART, but due to side branch loss (posterolateral branch) the patient developed acute right ventricular failure
2	STEMI	LAD	Side-branch ostial	Yes	Retrograde	Yes	and progressive cardiogenic shock. Retrograde LAD CTO PCI via SVG (reverse CART) with Ellis 2 coronary perforation without pericardial effusion. Patient developed cardiogenic shock.
3	NSTEMI	RCA	Nonostial	Yes	Retrograde	Yes	Successful retrograde CTO crossing (reverse CART) via an epicardial collateral, but patient had an Ellis 3 coronary perforation that led to cardiogenic shock despite LVAD escalation (Impella CP to Tandem Heart)
4	Unstable angina	RCA	Nonostial	Yes	Retrograde	Yes	Successful retrograde CTO crossing (reverse CART), but balloon uncrossable lesion that required laser atherectomy resulting in perforation and tamponade. The patient developed progressive cardiogenic shock that required left and right sided support, but eventually developed multi-organ failure (likely related to acute right ventricular failure).
5	Stable angina	LCX	Side-branch ostial	Yes	ADR	Yes	Patient had coronary perforation and subsequent tamponade requiring pericardiocentesis that progressed to cardiogenic shock.
6*	Unstable angina	LAD + RCA	Aorto-ostial (RCA)	Yes + Yes	ADR + retrograde	Yes	PCI of 2 target CTOs was attempted with prophylactic LVAD support (last remaining conduit). Both of them were recanalized and additional non-CTO PCI (left main and first diagonal branch) was performed, had hemorrhagic stroke and died.
7	Stable angina	LCX + RCA	Side-branch ostial (LCX)	No + No	ADR	Yes	Two target CTOs were attempted without success Patient had coronary perforation and subsequent tamponade, complicated with left main thrombosis that led to cardiogenic shock
8	NSTEMI	LAD	Nonostial	No	Retrograde	Yes	Patient with RCA CTO and left ventricular ejection fraction of 27%. He underwent rotational atherectomy of the proximal LAD to facilitate retrograde crossing via septal collaterals but had hemodynamic collapse and ventricular fibrillation, requiring CPR and LVAD insertion
9	Stable angina	RCA	Nonostial	Yes	AWE	No	Patient had a balloon undilatable CTO requiring rotational atherectomy that resulted in perforation (treated with covered stent), tamponade requiring pericardiocentesis with subsequent ventricular fibrillation and cardiogenic shock.
Stroke 6*	Unstable angina	LAD + RCA	Aorto-ostial (RCA)	Yes + Yes	ADR + retrograde	Yes	Two CTOs were attempted with prophylactic LVAD support (due to last remaining conduit) Both of them were recanalized and additional non-CTO PCI was performed in the left mair and first diagonal branch. The patient developed stroke (hemorrhagic) and died in hospital.
10	Stable angina	RCA	Aorto-ostial	Yes	Retrograde	Yes	Donor artery dissection (left main) occurred durin, retrograde CTO PCI and was treated with additional stenting, but due to progressive cardiogenic shock patient required LVAD support. He subsequently had ischemic stroke and bleeding.

AWE, antegrade wire escalation, ADR, antegrade dissection and re-entry; CAD, coronary artery disease; CPR, cardiopulmonary resuscitation; LAD, left anterior descending artery; LCX, left circumflex artery; LVAD, left ventricular assist device; RCA, right coronary artery; VF, ventricular fibrillation.

* Patient had both in-hospital death and procedure related stroke (hemorrhagic).

Α

OR Variables CI 95% p value Age * 1.09 0.96-1.25 0.184 Anemia † 2.48 0.72-8.47 0.149 Balloon uncrossable lesion 1.86 0.50-6.90 0.352 Baseline creatinine (mg/dL) II 1.34 0.90-2.01 0.150 **Ostial lesion location** 1.29 0.37-4.51 0.694 Proximal cap ambiguity 4.21 1.22-14.47 0.023 Retrograde technique 3.08 0.94-10.08 0.063

0.07	1.00	15.00
Lower risk		Higher risk
<u> </u>		

В	Variables		OR	CI 95%	p value
	Adequate distal landing zone	-•	1.87	1.00-3.51	0.051
	Balloon uncrossable lesion		0.64	0.28-1.44	0.283
	Balloon undilatable lesion		0.86	0.37-2.01	0.732
	Distal cap at bifurcation	_	0.47	0.26-0.85	0.012
	Interventional collaterals		1.95	1.09-3.49	0.025
	Intra-lesion tortuosity		0.86	0.47-1.60	0.642
	Moderate to severe calcification		0.60	0.31-1.16	0.127
	Ostial lesion location		1.27	0.59-2.75	0.541
	Prior PCI		0.85	0.45-1.61	0.627
	Proximal cap ambiguity		0.45	0.25-0.80	0.007
		0.10 1.00 10.00			
		Lower success Higher success			

Figure 4. Multivariable logistic regression of baseline clinical and angiographic characteristics for in-hospital major adverse cardiovascular events (A) and for procedural success (B) in patients undergoing CTO PCI. *Per 5 unit (year) change in regressor. [†]Defined as preprocedural hematocrit < 39% for men and < 36% for women. ^{||}Per 1 unit (mg/dL) change in regressor.

Technical outcomes	Aorto-ostial CTOs ($n = 96$)	Side-branch ostial CTOs ($n = 73$)	Nonostial CTOs $(n = 831)$	P value
Crossing strategy used				
• AWE	66.7% (64)	90.4% (66)	88.6% (736)	< 0.001
• ADR	33.3% (32)	30.1% (22)	29.2% (243)	0.706
 Retrograde 	66.7% (64)	38.4% (28)	28.5% (237)	< 0.001
First crossing strategy				< 0.001
• AWE	58.3% (56)	82.2% (60)	84.4% (700)	
• ADR	5.2% (5)	1.4% (1)	6.4% (53)	
 Retrograde 	36.5% (35)	16.4% (12)	9.2% (76)	
Final crossing strategy				< 0.001
• AWE	26.3% (25)	54.2% (39)	51.2% (424)	
• ADR	16.9% (16)	12.5% (3)	16.9% (140)	
 Retrograde 	41.1% (39)	15.3% (11)	18.0% (116)	
• None	15.8% (15)	18.1% (13)	14.0% (149)	
Technical success	81.3% (58)	79.5% (58)	83.9% (697)	0.531
Procedural outcomes	Aorto-ostial CTOs ($n = 96$)	Side-branch ostial CTOs ($n = 72$)	Nonostial CTOs ($n = 803$)	P value
Procedural success	77.1% (74)	77.8% (56)	82.6% (660)	0.280
Procedure time (min)*	170 (109, 277)	184 (113, 237)	115 (71, 180)	< 0.001
Contrast volume (mL)*	260 (200, 363)	246 (184, 339)	255 (190, 340)	0.368
Patient AK dose (Gray)*	3.1 (2.0, 4.6)	3.3 (2.3, 4.7)	2.8 (1.7, 4.0)	0.054
Fluoroscopy time (min)*	71.9 (44.3, 108.3)	71.0 (33.7, 97.9)	40.5 (24.3, 67.5)	< 0.001
In-hospital MACE	5.2% (5)	4.2% (3)	2.2% (18)	0.169
• Death	2.1% (3)	4.2% (2)	0.5% (4)	0.004
• Acute MI	2.1% (2)	0.0% (0)	0.5% (4)	0.136
• Stroke	2.1% (2)	0.0% (0)	0.0% (0)	0.001
• Re-PCI	0.0% (0)	0.0% (0)	0.3% (2)	0.811
• Re-CABG	0.0% (0)	0.0% (0)	0.4% (3)	0.730
 Pericardiocentesis 	1.0% (1)	1.3% (1)	1.4% (10)	0.978
 Perforation 	6.3% (6)	4.2% (3)	3.2% (26)	0.315

Bold indicates significant values.

ADR, antegrade dissection and re-entry; AK, air kerma; AWE, antegrade wire escalation; CABG, coronary artery bypass graft; CTO, chronic total occlusion; LVAD, left ventricular assist device; MACE, major adverse cardiac event; MI, myocardial infraction; PCI, percutaneous coronary intervention.

* Median (interquartile range).

(77.1% vs 77.8% and 82.6%, P = 0.280), and with similar in-hospital major complication rates (5.2% vs 4.2% and 2.2%, P = 0.169). In-hospital mortality was significantly higher in the side-branch ostial CTO group compared with aorto-ostial and nonostial CTOs (4.2% vs 2.1% and 0.5%, P = 0.004), whereas procedure-related stroke only occurred after aorto-ostial CTO PCIs (2.1% vs 0.0% and 0.0%, P = 0.001).

Discussion

To the best of our knowledge, this is the first systematic study of ostial CTO PCI. The key findings were that, compared with nonostial CTOs, ostial CTOs are common, representing 16.9% of all CTO PCIs and are associated with high lesion complexity, are more likely to require retrograde crossing, have similar procedural success, yet carry higher risk for in-hospital major complications.

Ostial CTOs were the target lesions in approximately 1 out of 6 patients in our study population (16.9%), and these patients had a higher incidence of coronary disease risk factors (diabetes mellitus, dyslipidemia, and history of CAD). Patients with ostial CTOs had lower baseline ejection fraction, possibly as a consequence of the proximal vessel obstruction that may affect a larger myocardial mass²² and were more likely referred for PCI for ACS. Most patients with ostial CTOs received antianginal therapy at maximal tolerated dose (80.2%) and had higher rates of previous MI, CABG, and PCI, highlighting their increased baseline risk and more complex coronary anatomy. Ostial CTOs were more likely to be located in previously bypassed vessels and to have proximal-cap ambiguity, tortuosity, and severe calcification. Ostial lesions were also more often associated with severely diseased distal vessels that could hinder application of antegrade dissection re-entry techniques. However, ostial CTOs often had interventional collaterals (mostly contralateral) that facilitated use of the retrograde approach. The most common CTO target vessel was the RCA (59.9%); left anterior descending (LAD) CTOs were less common, possibly because of patent left internal mammary grafts.

As anticipated, retrograde techniques were used more commonly in ostial CTO PCIs and were often used as the initial crossing strategy in very complex CTOs (mean J-CTO score: 3.7 ± 0.8). However, antegrade wire escalation remained the most common initial crossing strategy (68.6%), even in aorto-ostial lesions (58.3%). As presented in Supplemental Table S1, the retrograde approach was similarly successful in ostial and nonostial lesions with similar risk for in-hospital MACE (5.5% vs 4.7%, P = 0.773). Use of retrograde techniques likely contributed to the high rates of success achieved in ostial CTO PCI but should be used with caution, as they are associated with increased risk for complications as compared with antegrade-only techniques.²³

Ostial CTO location has been associated with higher risk for procedural failure in 2 previous studies that developed CTO scoring systems^{4,5} (although neither provided a definition for ostial CTO). Galassi et al. created the ORA-score (**O**stial Location of Proximal Cap, **R**entrop < 2 Collateral Filling, Patient **A**ge \geq 75), based upon 1076 CTO PCIs performed by a single operator over a period of 10 years.⁴ The prevalence of ostial CTOs was 14.1% overall and increased over time from 11.7% during 2005 to 2009 to 15.5% during 2010 to 2014 (P = 0.203). The Ellis scoring system includes ostial location as a predictor of procedure failure along with several other variables (proximal-cap ambiguity, operator experience, adequate distal target, lesion length > 10 mm, tortuosity, calcification, and collateral score²⁴).⁵ In a single-operator study, Fang et al. compared ostial LAD CTO PCIs (n = 70) with any other CTO PCI (n = 551) and showed similar procedural success rates (80.0% vs 81.9%, P = 0.706) but higher use of contrast material and longer procedure and fluoroscopy time in the ostial LAD group. This study, however, focused on identifying the clinical and angiographic predictors of successful ostial LAD CTO PCI.

Our study is in agreement with the aforementioned reports, showing similarly high rates of success with ostial and nonostial CTOs. The risk for major in-hospital complications was numerically higher in ostial CTOs (4.8% vs 2.2%, P = 0.108), but there was no significant association on multivariable analysis, suggesting that potentially increased risk may be related to more adverse baseline clinical characteristics and more frequent use of retrograde techniques. In the future, novel techniques, such as real-time computed tomography guidance²⁵ might improve the success and safety of the procedure.

Our study has limitations. First, we only included in-hospital outcomes without long-term follow-up. Second, there was no core laboratory assessment of the study angiograms or clinical event adjudication. Third, ostial lesions were defined as lesions located within 5 mm from the coronary orifice, which is different from the 3-mm cutoff used in the Syntax score.²⁶ Fourth, the procedures were performed in dedicated, high-volume CTO centres by experienced operators, limiting extrapolation to less experienced operaators and lower-volume centres that may be less likely to attempt PCI of such lesions and opt for medical therapy or surgical revascularization instead.

Conclusions

In conclusion, as compared with nonostial CTOs, ostial CTOs are more challenging to recanalize and more often require use of the retrograde approach. However, high rates of success can be achieved with an acceptable—albeit numerically higher—risk of major complications.

Acknowledgements

Study data were collected and managed using Research Electronic Data Capture (REDCap) electronic data capture tools hosted at the Minneapolis Heart Institute Foundation, Minneapolis, Minnesota. REDCap is a secure, web-based application designed to support data capture for research studies, providing (1) an intuitive interface for validated data entry; (2) audit trails for tracking data manipulation and export procedures; (3) automated export procedures for seamless data downloads to common statistical packages; and (4) procedures for importing data from external sources.

Funding Sources

The PROGRESS CTO registry has received support from the Abbott Northwestern Hospital Foundation, Minneapolis, MN.

Disclosures

M. Nicholas Burke: consulting and speaker honoraria from Abbott Vascular and Boston Scientific. Dimitri Karmpaliotis: speaker honoraria: Abbott Vascular, Boston Scientific, Medtronic, Vascular Solutions. Khaldoon Alaswad: consulting fees from Terumo and Boston Scientific; consultant, no financial, Abbott Laboratories. Farouc A. Jaffer: Consultant: Abbott Vascular and Boston Scientific. Research grant: Canon, Siemens and National Institutes of Health. Robert W. Yeh: Career Development Award (1K23HL118138) from the National Heart, Lung, and Blood Institute. Mitul Patel: speakers' bureau for Astra Zeneca. Ehtisham Mahmud: consulting fees from Medtronic and Corindus; speaker's fees from Medtronic, Corindus, and Abbott Vascular; educational program fees from Abbott Vascular; and clinical events committee fees from St Jude. Santiago Garcia: consulting fees from Medtronic. Jeffrey W. Moses: consultant to Boston Scientific and Abiomed. Nicholas J. Lembo: Speaker bureau: Medtronic; advisory board Abbott Vascular and Medtronic. Manish Parikh: speaker bureau: Abbot Vascular, Medtronic, CSI, BSC, Trireme; advisory boards: Medtronic, Abbott Vascular, Philips. Ajay J. Kirtane: Institutional research grants to Columbia University from Boston Scientific, Medtronic, Abbott Vascular, Abiomed, St Jude Medical, Vascular Dynamics, Glaxo SmithKline, and Eli Lilly. Ziad A. Ali: consultant fees/honoraria from St Jude Medical, and Astra-Zeneca Pharmaceuticals; ownership interest/partnership/ principal in Shockwave Medical and VitaBx Inc; and research grants from Medtronic and St Jude Medical. Bavana V. Rangan: Research grants from InfraReDx, Inc., and The Spectranetics Corporation. Subhash Banerjee: research grants from Gilead and the Medicines Company; consultant/speaker honoraria from Covidien and Medtronic; ownership in MDCARE Global (spouse); intellectual property in Hygeia-Tel. Emmanouil S. Brilakis: consulting/speaker honoraria from Abbott Vascular, American Heart Association (associate editor Circulation), Amgen, Boston Scientific, Cardiovascular Innovations Foundation (Board of Directors), CSI, Elsevier, GE Healthcare, and Medtronic; research support from Siemens, Regeneron, and Osprey. Shareholder: MHI Ventures. Board of Trustees: Society of Cardiovascular Angiography and Interventions. The remaining authors have no conflicts of interest to disclose.

References

- 1. Helmy TA, Sanchez CE, Bailey SR. Coronary and peripheral stenting in aorto-ostial protruding stents: the balloon assisted access to protruding stent technique. Cathet Cardiovasc Interv 2016;87:735-41.
- Kassimis G, Raina T. GuideLiner extension catheter-facilitated side-strut stenting technique for the treatment of right coronary artery ostial instent restenosis. Cardiovasc Revasc Med 2018;19:133-6.
- Uehara Y, Shimizu M, Yoshimura M. A novel technique for catheter engagement of protruding aorto-ostial stent. Cathet Cardiovasc Interv 2014;83:1093-6.

- 4. Galassi AR, Boukhris M, Azzarelli S, Castaing M, Marza F, Tomasello SD. Percutaneous coronary revascularization for chronic total occlusions: a novel predictive score of technical failure using advanced technologies. JACC Cardiovasc Interv 2016;9:911-22.
- Ellis SG, Burke MN, Murad MB, et al. Predictors of successful hybridapproach chronic total coronary artery occlusion stenting: an improved model with novel correlates. JACC Cardiovasc Interv 2017;10:1089-98.
- Nicholson W, Harvey J, Dhawan R. E-CART (ElectroCautery-Assisted Re-enTry) of an aorto-ostial right coronary artery chronic total oocclusion: first-in-man. JACC Cardiovasc Interv 2016;9:2356-8.
- Mashayekhi K, Valuckiene Z, Neuser H, et al. "Spiral stenting": creating a subintimal neo-luminal helix around a massively calcified ostial chronic total occlusion of the right coronary artery in a patient with recurrent ventricular tachycardia. J Thorac Dis 2016;8:e1564-9.
- 8. Hari P, Kirtane AJ, Bangalore S. Retrograde approach to an ostial left anterior descending chronic total occlusion through a left internal mammary artery graft. Cathet Cardiovasc Interv 2016;87:e224-8.
- Kane G, Rajani R, Parekh M. Retrograde revascularization of ostial left main CTO using internal mammary artery byepass graft: a case report. Int J Cardiol 2016;222:319-20.
- Alegria-Barrero E, Teijeiro-Mestre R, San Martin MA, Martos R, Garcia E. Successful recanalization of a blind stumpless aorto-ostial left main chronic total occlusion. Int J Cardiol 2014;176:e94-5.
- Dai J, Katoh O, Kyo E, Tsuji T, Watanabe S, Ohya H. Antegrade approach to stumpless chronic total occlusion of ostial left anterior descending artery: first using a side branch cutting technique. Hell J Cardiol 2014;55:70-6.
- 12. Alegria-Barrero E, Chan PH, Di Mario C. New strategy for a stumpless aorto-ostial chronic total occlusion. Int J Cardiol 2012;161:e21-2.
- Londono JC, Singh V, O'Neill WW. Total aorto-ostial chronic occlusion of the right coronary artery successfully recanalized via retrograde approach. Cathet Cardiovasc Interv 2011;78:400-4.
- Talanas G, Garbo R. Importance of IVUS in the treatment with retrograde approach of a long in-stent chronic total occlusion of ostial right coronary artery: a case report. Cardiovasc Revasc Med 2017;18:58-62.
- Corrigan FE 3rd, Karmpaliotis D, Samady H, Lerakis S. Ostial right coronary chronic total occlusion: transesophageal echocardiographic guidance for retrograde aortic re-entry. Cathet Cardiovasc Interv 2018;91:1070-3.
- Wallace EL, Ziada KM. Intravascular-ultrasound assisted localization and revascularization of an ostial chronic total occlusion: utility of near-field and far-field imaging. J Invasive Cardiol 2015;27:e37-9.
- 17. Dautov R, Abdul Jawad Altisent O, Rinfret S. Stumpless chronic total occlusion with no retrograde option: multidetector computed

tomography-guided intervention via bi-radial approach utilizing bioresorbable vascular scaffold. Cathet Cardiovasc Interv 2015;86:E258-62.

- Thygesen K, Alpert JS, Jaffe AS, et al. Third universal definition of myocardial infarction. J Am Coll Cardiol 2012;60:1581-98.
- 19. Morino Y, Abe M, Morimoto T, et al. Predicting successful guidewire crossing through chronic total occlusion of native coronary lesions within 30 minutes: the J-CTO (Multicenter CTO Registry in Japan) score as a difficulty grading and time assessment tool. JACC Cardiovasc Interv 2011;4:213-21.
- 20. Christopoulos G, Kandzari DE, Yeh RW, et al. Development and validation of a novel scoring system for predicting technical success of chronic total occlusion percutaneous coronary interventions: the PROGRESS CTO (Prospective Global Registry for the Study of Chronic Total Occlusion Intervention) score. JACC Cardiovasc Interv 2016;9: 1-9.
- 21. Danek BA, Karatasakis A, Karmpaliotis D, et al. Development and validation of a scoring system for predicting periprocedural complications during percutaneous coronary interventions of chronic total occlusions: the Prospective Global Registry for the Study of Chronic Total Occlusion Intervention (PROGRESS CTO) complications score. J Am Heart Assoc 2016;5.
- Garcia S, Alraies MC, Karatasakis A, et al. Coronary artery spatial distribution of chronic total occlusions: insights from a large US registry. Cathet Cardiovasc Interv 2017;90:23-30.
- Tajti P, Karmpaliotis D, Alaswad K, et al. The hybrid approach to chronic total occlusion percutaneous coronary intervention: update from the PROGRESS CTO registry. JACC Cardiovasc Interv 2018;11: 1325-35.
- Werner GS, Ferrari M, Heinke S, et al. Angiographic assessment of collateral connections in comparison with invasively determined collateral function in chronic coronary occlusions. Circulation 2003;107:1972-7.
- Ghoshhajra BB, Takx RAP, Stone LL, et al. Real-time fusion of coronary CT angiography with x-ray fluoroscopy during chronic total occlusion PCI. Eur Radiol 2017;27:2464-73.
- 26. Sianos G, Morel MA, Kappetein AP, et al. The SYNTAX Score: an angiographic tool grading the complexity of coronary artery disease. EuroIntervention 2005;1:219-27.

Supplementary Material

To access the supplementary material accompanying this article, visit the online version of *Canadian Journal of Cardiology* at www.onlinecjc.ca and at https://doi.org/10.1016/j. cjca.2018.07.472.