

pendix and the superior vena cava (6). Both activation mapping and differential pacing maneuvers are useful in PV electrogram analysis. One of distinguishing features of far-field PV signals is that as the recording catheter is advanced distally, the amplitude of the signal decreases. This feature contrasts with signals obtained in our case, where signals became more accentuated as the catheter was advanced distally into the vein. IB fibers, inserted into the PV region that is distal to the antrum, give rise to PV potentials that become earlier and have higher amplitude as the recording catheter is advanced distally inside the PV.

In this case, we would like to emphasize the importance of investigating PV potentials before attributing them as far-field signals, as this may be an important determinant in the ablation success.

Conclusion

This case illustrates the presence of an electrical connection tract, i.e., the IB, between the posterior right atrium and anterior aspect of RSPV which could only be abolished by right atrial ablation.

Informed consent: Written informed consent was obtained from this patient.

References

1. Haïssaguerre M, Jaïs P, Shah DC, Takahashi A, Hocini M, Quiniou G, et al. Spontaneous initiation of atrial fibrillation by ectopic beats originating in the pulmonary veins. *N Engl J Med* 1998; 339: 659-66.
2. Cheema A, Dong J, Dalal D, Marine JE, Henrikson CA, Spragg D, et al. Incidence and time course of early recovery of pulmonary vein conduction after catheter ablation of atrial fibrillation. *J Cardiovasc Electrophysiol* 2007; 18: 387-91.
3. Kim TH, Park J, Uhm JS, Joung B, Lee MH, Pak HN. Pulmonary vein reconnection predicts good clinical outcome after second catheter ablation for atrial fibrillation. *Europace* 2017; 19: 961-7.
4. Patel PJ, D'Souza B, Saha P, Chik WWB, Riley MP, Garcia FC. Electroanatomic Mapping of the Intercaval Bundle in Atrial Fibrillation. *Circ Arrhythm Electrophysiol* 2014; 7: 1262-7.
5. Keith A, Flack M. The Form and Nature of the Muscular Connections between the Primary Divisions of the Vertebrate Heart. *J Anat Physiol* 1907; 41(Pt 3): 172-89.
6. Kircher S, Sommer P. Electrophysiological Evaluation of Pulmonary Vein Isolation. *J Atr Fibrillation* 2013; 6: 934.

Address for Correspondence: Dr. Emir Baskovski,
Ankara Üniversitesi Tıp Fakültesi,
Kardiyoloji Anabilim Dalı,
06340, Ankara - Türkiye
Phone: +90 534 329 44 09
E-mail: emirbaskovski@gmail.com

©Copyright 2020 by Turkish Society of Cardiology - Available online at www.anatoljcardiol.com

DOI:10.14744/AnatolJCardiol.2019.06709



Giant cell arteritis presenting with pericardial effusion, hoarseness, and amaurosis

Blanka Morvai-Illés*, **Gergely Ágoston***, **Ágnes Séllei¹**,
László Kovács**, **Albert Varga***

Departments of *Family Medicine, and **Rheumatology and Immunology, Faculty of Medicine, University of Szeged; Szeged-Hungary

¹Department of Radiology, Affidea Diagnosztika Kft.; Szeged-Hungary

Introduction

Although pericardial effusion is a common finding, in most of the cases, its etiology remains unclear (1). Sometimes, however, by using a multidisciplinary approach, a treatable condition can be diagnosed.

Case Report

A 68-years-old woman with a 1-year-long history of dyspnea occurring at minimal exertion and complaining of dizziness was admitted to our hospital. She reported a weight loss of 66 lbs (30 kg) in a year. Diffuse articular complaints were intermittently present. No fever, nocturnal sweating, headache, or any other symptoms were present. Her physical examination was unremarkable, and no tenderness or enlargement of the temporal artery could be detected.

The year before, due to difficulty at breathing, an emergency chest computed tomography (CT) was performed in this patient. An intramural hematoma of the ascending aorta was described, which was treated conservatively. During the same year, the hoarseness occurred. Left-sided recurrent nerve paralysis was discovered, and endoscopic arytenoid lateropexy was performed. The patient's medical history was remarkable for diabetes mellitus, hypertension, and cataract on both eyes. Despite the cataract extraction, her left eye's visual acuity remained restricted for 4 years.

These symptoms could point toward several different diseases, such as cardiac failure, coronary disease, aortic dissection, renal disease, malignancy, autoimmune disease, and panic syndrome.

Upon admission, the patient's blood pressure was in the normal range, and the electrocardiography (ECG) and the chest X-ray did not indicate any anomalies. The blood test showed only an elevated erythrocyte sedimentation rate (52 mm/h). The blood count, C-reactive protein, and renal and thyroid functions were within normal limits. During the 6-minute walk test, the patient could barely walk for 120 meters, and her oxygen saturation dropped from 97% to 82%. TTE revealed a dilated ascending aorta (35 mm) and pericardial effusion near



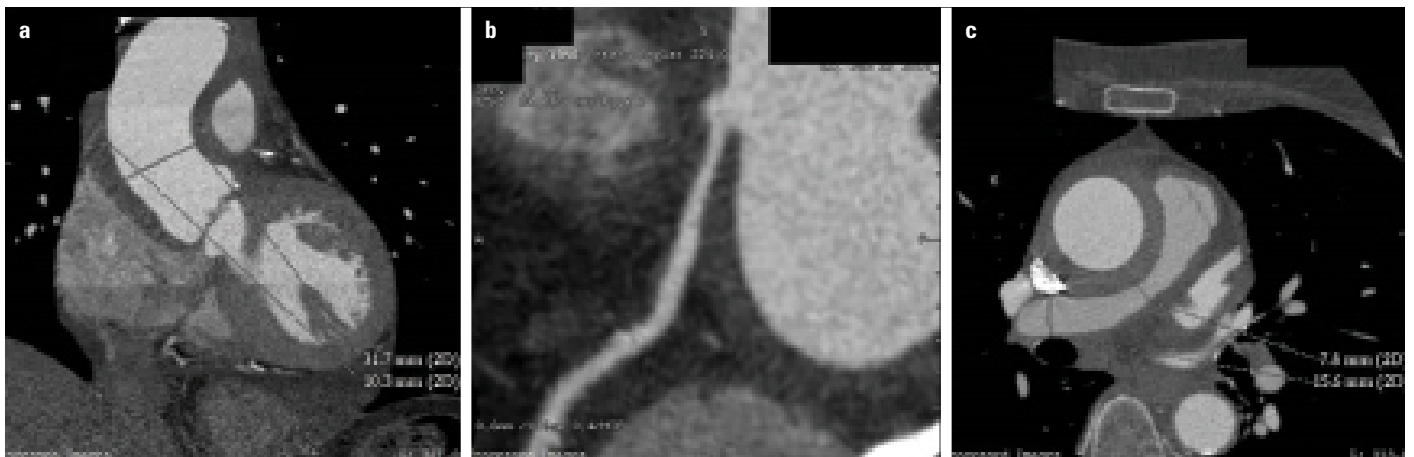

Figure 1. Cardiac computed tomography after admission: the thickened aortic wall (a), the stenosis in the right coronary artery (b), and the thickening of the wall of the pulmonary trunk and the pulmonary arteries with stenosis on the left pulmonary artery (c)

the right ventricle and the apex with a thickness of 10 mm, as well as Grade I aortic, mitral, and tricuspid insufficiency. It was possible to rule out constrictive pericarditis with Doppler measurements. Thoracic CT angiography depicted a thickened aortic wall, but no intramural hematoma could be seen. By performing transesophageal echocardiography, we found that the ascending aortic wall was 9 mm, and the aortic arch was 5 mm thick, while the descending aorta was not affected. By then, the results of the autoimmune serology had arrived, which confirmed the ANCA positivity with elevated proteinase 3 (>200 U/mL) and elevated anti-RF IgM (149 U/mL) and anti-RF IgG (93 U/mL) levels. The ANA, SS-A, SS-B, anti-Scl-70, anti-Jo-1, anti-RNP-70, anti-RNP, anti-Sm, anti-centromere, and anti-MPO antibody levels were within normal limits. No signs of intraabdominal inflammation could be seen on the abdominal Doppler ultrasound. Cardiac CT showed that the thickened aortic wall caused a 40% stenosis in the proximal part of the right coronary artery and that the walls of the pulmonary trunk and pulmonary arteries were also affected. In addition, a stenosis of 53% could be observed on the left pulmonary artery (Fig. 1). The carotid Doppler ultrasound revealed a well-defined thickening of the wall of the right common carotid artery. Regarding the left-side amaurosis, despite the patient's previous cataract operation, an ophthalmologist consultant was involved. The physical examination of our patient's eyes revealed the discoloration of the optic disc. The visually evoked potential on the left side was subnormal, while on the right side, it was physiological. During the pattern electroretinography, normal response was depicted on the right side, but on the left side, the potential was hardly elevated from the noise level, which was highly suggestive of anterior ischemic optic neuropathy.

These results supported the diagnosis of arteritic ischemic optic neuropathy. Having considered the involvement of the great arteries, the ophthalmological complication (2), and the lack of characteristic symptoms of Wegener's granulomatosis, giant cell arteritis was diagnosed. The patient was put on meth-



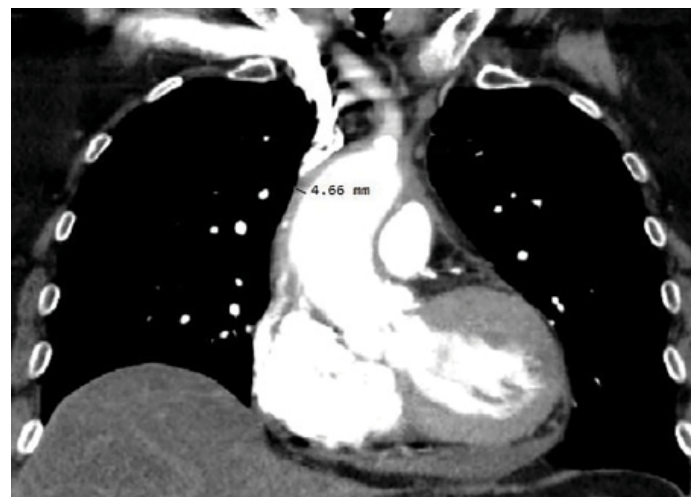

Figure 2. Thoracic computed tomography after 3 years of therapy: The ascending aorta and the aortic arch were 5–8 mm thick

ylprednisolon and methotrexate therapy, and her symptoms and pericardial effusion gradually decreased.

After 3 years of therapy, the aorta was 5–8 mm thick on CT (Fig. 2), with a minimal pericardial effusion that reoccurred, but the patient was still free of symptoms, and her erythrocyte sedimentation rate also became normal.

Discussion

Giant cell arteritis is a chronic, often granulomatous vasculitis of large- and medium-sized arteries, involving mainly the cranial branches of the aorta, which occurs in patients aged >50 years (3). The most common symptoms are new-onset localized headache, visual disturbances, polymyalgia rheumatica, jaw claudication, and an elevated erythrocyte sedimentation rate and/or C-reactive protein. Four to five percent of patients have normal erythrocyte sedimentation rate and C-reactive protein at diagnosis (4).

The enlargement of either the pulmonary artery or the aorta can result in a left-sided recurrent nerve palsy, although this has rarely been reported as a complication of giant cell arteritis (5). Cardiac involvement is also rare in giant cell arteritis, and it usually appears as coronary arteritis and myocardial infarction (6). Pulmonary involvement is a rare complication and can be the cause of respiratory symptoms. Its diagnosis is challenging, requiring often the use of positron emission tomography/CT to assess the exact extension of arteritis (7). Unfortunately, this method was unavailable at that time in our center.

The gold standard of the diagnosis is temporal artery biopsy, although this can give a false-negative result in 15%–40% of the cases (8). Because of a great possibility that the temporal artery was not affected, temporal artery biopsy was considered unnecessary.

In the present case, the diagnostic difficulties were caused by the atypical appearance of giant cell arteritis. The vascular involvement was specific to both Takayasu- and giant cell arteritis, although our patient was much older than 50 years at the onset of the disease, which would have been very uncommon in Takayasu arteritis. In addition, some of the main manifestations of temporal arteritis were also missing. Although the autoimmune serology suggested the presence of granulomatosis with polyangiitis, the clinical appearance was against small vessel vasculitis. The ophthalmologic examination with electrophysiological examination led to the final proof: According to the literature, arteritic anterior ischemic optic neuropathy is associated with giant cell arteritis in most of the cases (2).

Conclusion

Pericardial effusion is still an extraordinary manifestation of temporal arteritis, but the exact prevalence is unknown. Although it is usually asymptomatic, it can lead to the final diagnosis, and the development of aortic aneurysm can be prevented.

Acknowledgments: The corresponding author gratefully acknowledges the teaching efforts of the co-authors and the assistance of the nurses in the 2nd Department of Internal Medicine of University of Szeged.

Informed consent: Written informed consent was obtained from the patient.

Video 1. Thickened aortic wall on transesophageal echocardiography: The ascending aortic wall was 9 mm and the aortic arch was 5 mm thick.

References

1. Khandaker MH, Espinosa RE, Nishimura RA, Sinak LJ, Hayes SN, Melduni RM, et al. Pericardial disease: diagnosis and management. *Mayo Clin Proc* 2010; 85: 572-93. [CrossRef]
2. Biouesse V, Newman NJ. Ischemic Optic Neuropathies. *N Engl J Med* 2015; 372: 2428-36. [CrossRef]
3. Jennette JC, Falk RJ, Bacon PA, Basu N, Cid MC, Ferrario F, et al. 2012 revised International Chapel Hill Consensus Conference Nomenclature of Vasculitides. *Arthritis Rheum* 2013; 65: 1-11. [CrossRef]
4. Solans-Laque R, Fonseca E, Escalante B, Martinez-Zapico A, Fraile G, Perez-Conesa M, et al. Giant cell arteritis with normal inflammatory markers at diagnosis. *Ann Rheum Dis* 2018; 77 (Suppl 2): 1490.
5. Edrees A. Ortner's syndrome as a presenting feature of giant cell arteritis. *Rheumatol Int* 2012; 32: 4035-6. [CrossRef]
6. Knockaert DC. Cardiac involvement in systemic inflammatory diseases. *Eur Heart J* 2007; 28: 1797-804. [CrossRef]
7. Shu X, Xu X, Peng Q, Lu X, Ma L, Mi N, et al. Diagnostic value of PET/CT for giant cell arteritis combined with pulmonary embolism presenting: Case report and literature review. *Medicine (Baltimore)* 2017; 96: e7651. [CrossRef]
8. Chong EW, Robertson AJ. Is temporal artery biopsy a worthwhile Procedure? *ANZ J Surg* 2005; 75: 388-91. [CrossRef]

Address for Correspondence: Blanka Morvai-Illés, MD,
Department of Family Medicine,
Faculty of Medicine,
University of Szeged;
6720 Szeged, Tisza Lajos krt. 109.,
Szeged-Hungary
Phone: +36706066035
Fax: +3662542331
E-mail: illesblanka@gmail.com

©Copyright 2020 by Turkish Society of Cardiology - Available online
at www.anatoljcardiol.com
DOI:10.14744/AnatolJCardiol.2019.00502



Happy heart syndrome mimicking acute pulmonary embolism and acute coronary syndrome

Ömer Doğan Alataş*, Murat Biteker**

Departments of *Emergency, and **Cardiology, Muğla Sıtkı Koçman University Education and Research Hospital; Muğla-Turkey

Introduction

Takotsubo cardiomyopathy (TC), also named as the “broken heart syndrome (BHS),” “apical ballooning syndrome,” or “stress-induced cardiomyopathy,” is characterized by transient left ventricular systolic dysfunction without an evidence of obstructive coronary artery disease (1). Postmenopausal women account for approximately 90% of the cases (1). Recent studies have shown that TC can be triggered by negative as well as positive life events, owing to which it is also known as the “happy heart syndrome” (HHS) (2). However, it is frequently triggered by physically or emotionally stressful events such as the receipt of bad news; incidents of death, accidents, and natural disasters; or presence of complicated medical diseases as well as events