

SURGICAL ANATOMY

- 1137** Fascial Anatomy and Its Relevance in Safe Laparoscopic Hysterectomy

MANAGEMENT OF ABNORMAL UTERINE BLEEDING

- 1153** Treatment of Women With an Endometrial Polyp and Heavy Menstrual Bleeding: A Levonorgestrel-Releasing Intrauterine Device or Hysteroscopic Polypectomy?
- 1203** Combined Endometrial Ablation and Levonorgestrel Intrauterine System Use in Women With Dysmenorrhea and Heavy Menstrual Bleeding: Novel Approach for Challenging Cases
- 1225** Endometrial Ablation in Women With Abnormal Uterine Bleeding Related to Ovulatory Dysfunction: A Cohort Study
- 1237** Removal of Endometrial Polyps: Hysteroscopic Morcellation Versus Bipolar Resectoscopy, a Randomized Trial

HYSTERECTOMY AND MORCELLATION

- 1142** Morcellation in Canada: Perspectives on Current Practices and Future Implications
- 1244** Vaginal Uterine Morcellation Within a Specimen Containment System: A Study of Bag Integrity

PATIENT OUTCOMES: QUALITY OF LIFE AND INJURY

- 1124** Improving Patient Outcomes in Gynecology: The Role of Large Data Registries and Big Data Analytics
- 1208** Change in Pain and Quality of Life Among Women Enrolled in a Trial Examining the Use of Narrow Band Imaging During Laparoscopic Surgery for Suspected Endometriosis
- 1252** Comprehensive Assessment of the Impact of Laparoscopic Ovarian Cystectomy on Ovarian Reserve
- 1278** Laparoscopic Hysterectomy and Urinary Tract Injury: Experience in a Health Maintenance Organization



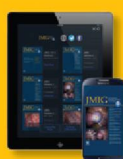

Go Digital with the JMIG App

www.aagl.org/jmigapp

Available now on iOS/Android/Kindle Devices

EDITOR-IN-CHIEF

Tommaso Falcone, M.D.
Cleveland Clinic Foundation
Cleveland, Ohio

DEPUTY EDITOR

Gary N. Frishman, M.D.
The Warren Alpert Medical
School of Brown University
Providence, Rhode Island

MEDIA EDITOR

António Setúbal, M.D.
Hospital da Luz
Lisbon, Portugal

ASSOCIATE EDITOR

Rosanne M. Kho, M.D.
Columbia University
Medical Center
New York, New York

ASSOCIATE EDITOR

Pedro T. Ramirez, M.D.
MD Anderson Cancer Center
Houston, Texas

STATISTICAL ASSOCIATE EDITOR

Jeffrey R. Wilson, Ph.D.
Arizona State University
Tempe, Arizona

EDITORIAL BOARD

- | | | | | |
|--|--|---|--|---|
| Jason A. Abbott, Ph.D.,
FRANZCOG,
St. Paul's, NSW, Australia | Jeffrey L. Cornella, M.D.
Scottsdale, Arizona | Volker R. Jacobs, M.D., Ph.D.,
MBA
Salzburg, Austria | Amanda Nickles Fader, M.D.
Baltimore, Maryland | John F. Steege, M.D.
Chapel Hill, North Carolina |
| Mauricio Simoes Abrão,
M.D.
Sao Paulo SP, Brazil | Patrick Culligan, M.D.
Morristown, New Jersey | David Marc Kushner, M.D.
Madison, Wisconsin | Mona E. Orady, M.D.
Rocky River, Ohio | Kevin James Edward Stepp,
M.D.
Charlotte, North Carolina |
| Nadeem Abu-Rustum, M.D.
New York, New York | Michael P. Diamond, M.D.
Augusta, Georgia | Ted T.M. Lee, M.D., FACOG
Pittsburgh, Pennsylvania | Marie Fidela R. Paraiso, M.D.
Cleveland, Ohio | John A. Thiel, M.D., FRCSC
Regina SK, Canada |
| Arnold P. Advincula, M.D.
New York, New York | Jon Ivar Einarsson, M.D.,
MPH
Boston, Massachusetts | Chyi-Long Lee, M.D., Ph.D.
Taoyuan County,
Taiwan, ROC | Amy J. Park, M.D.
Washington, D.C. | Togas Tulandi, M.D.,
MHCM
Beaconsfield, Quebec,
Canada |
| Ted L. Anderson, M.D.
Nashville, Tennessee | Pedro F. Escobar, M.D.
San Juan, Puerto Rico | Barbara S. Levy, M.D.
Washington, DC | William H. Parker, M.D.
Santa Monica, California | Paul K. Tulikangas, M.D.
Hartford, Connecticut |
| Danielle D. Antosh, M.D.
Houston, Texas | Abimbola O. Famuyide,
M.D.
Rochester, Minnesota | Anthony A. Luciano, M.D.
Southington, Connecticut | Marco Pinho de Oliveira,
M.D.
Rio de Janeiro, Brazil | Andrew J. Walter, M.D.
Roseville, California |
| Sawsan As-Sanie, M.D.,
MPH
Ann Arbor, Michigan | Martin Farrugia, M.D.,
MRCOG
London, United Kingdom | Stephen D. Lyons, M.D.
Sydney, NSW, Australia | Peter L. Rosenblatt, M.D.
Cambridge, Massachusetts | Johan van der Wat, Jr., M.D.,
Houghton, South Africa |
| Krisztina I. Bajzak, M.D.
St. John's, NL, Canada | Afshin Fazel, M.D.
Paris, France | Javier F. Magrina, M.D.
Phoenix, Arizona | Jim W. Ross, M.D.
Salinas, California | Mary Ellen Wechter, M.D.,
M.P.H.
Jacksonville, Florida |
| Jay M. Berman, M.D.
Southfield, Michigan | Emilo O. Fernandez, M.D.,
Santiago, Chile | Suketu Mansuria, M.D.
Pittsburgh, Pennsylvania | Joseph S. Sanfilippo, M.D.
Pittsburgh, Pennsylvania | Morris Wortman, M.D.
Rochester, New York |
| David M. Boruta, II, M.D.
Boston, Massachusetts | David A. Forstein, D.O.
Greenville, South Carolina | Charles E. Miller, M.D.
Naperville, Illinois | Bert Scoccia, M.D.
Chicago, Illinois | Chih-Feng Yen, M.D.
Tao-Yuan, Taiwan |
| Andrew I. Brill, M.D.
San Francisco, California | Antonio R. Gargiulo, M.D.
Boston, Massachusetts | Jose M. Mojarra-Estrada,
M.D.
Hermosillo Sonora, Mexico | Fatih Sendag, M.D.
Izmir, Turkey | Tao-Yuan, Taiwan |
| William M. Burke, M.D.
New York, New York | Mark H. Glasser, M.D.
San Rafael, California | Malcolm G. Munro, M.D.
Los Angeles, California | James M. Shwayder, M.D.,
JD
Jackson, Mississippi | Fulvio Zullo, M.D.
Napoli, Italy |
| Scott G. Chudnoff, M.D.
Bronx, New York | Fred M. Howard, M.D.
Rochester, New York | Ludovico Muzii, M.D.
Rome, Italy | Eugene Skalny, M.D.
Hillsborough, California | Errico Zupi, M.D.
Rome, Italy |
| Ettore Cicinelli, M.D.
Bari, Italy | Cheryl B. Iglesia, M.D.
Washington, DC | Camran R. Nezhat, M.D.
Palo Alto, California | Andrew I. Sokol, M.D.
Washington, DC | |
| Viviane F. Connor, M.D.,
FACOG
West Palm Beach, Florida | Keith B. Isaacson, M.D.
Newton, Massachusetts | Ceana H. Nezhat, M.D.
Atlanta, Georgia | Eric R. Sokol, M.D.
Stanford, California | |
| | Olav Istre, M.D., Ph.D.
Soeborg, Copenhagen,
Denmark | Farr R. Nezhat, M.D.
New York, New York | Eugenio Solima, M.D.
Milan, Italy | |
| | | | Meir Jonathon Solnik, M.D.
Los Angeles, California | |

MANAGING EDITOR

Linda Michels
Cypress, California

FORMER EDITORS

Jordan M. Phillips, M.D.,
Founding Editor, 1993-2002
Robert B. Hunt, M.D., Editor 1993-2003
Stephen L. Corson, M.D., Editor 2003-2012

EDITORIAL STAFF

Julie Nash, Editorial Manager
Lindsey Huckabee, Editorial Assistant
Beth Truax, Copy Editor

Table of Contents: November/December 2015 • Volume 22 Number 7

ON THE COVER

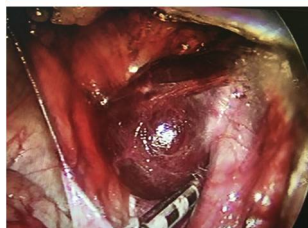

Fig. 1. External iliac vein aneurysm during laparoscopic pelvic node dissection.



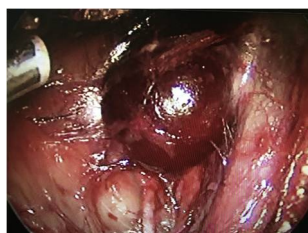

Fig. 2. External iliac vein aneurysm during laparoscopic pelvic node dissection.

IMAGES IN GYNECOLOGIC SURGERIES

External Iliac Vein Aneurysm

Pedro F. Escobar, MD, Jesus Manuel Salgueiro-Bravo, MD, Luis G. Del Pilar Rodriguez, MD, and Annie Vaillant, MD

(See page 1132)

EDITORIAL

The Importance of Transparency in Data Reporting

Keith Isaacson, MD, and Stephen L. Corson, MD

1123

SPECIAL ARTICLE

Improving Patient Outcomes in Gynecology: The Role of Large Data Registries and Big Data Analytics

Elisabeth A. Erekson, MD, MPH, and Cheryl B. Iglesia, MD

1124

IMAGES IN GYNECOLOGIC SURGERIES

An Unusual Uterine Cavity Phenomenon

Eran Meir Segev, MD, Yael Goldberg, MD, and Ofer Lavie, MD

1130

External Iliac Vein Aneurysm

Pedro F. Escobar, MD, Jesus Manuel Salgueiro-Bravo, MD, Luis G. Del Pilar Rodriguez, MD, and Annie Vaillant, MD

1132

Uterus-Like Mass: Issues on Pathogenesis

Jennifer K. Y. Ko, MBBS, MRCOG, and Vincent Y. T. Cheung, MBBS, FRCOG, FRCSC

1133

▶ VIDEO ARTICLES

Robotic-assisted Laparoscopic Repair of a Cesarean Section Scar Defect

Mohamad S. Mahmoud, MD, FACOG, and Farr R. Nezhat, MD, FACOG, FACS

1135

Fascial Anatomy and Its Relevance in Safe Laparoscopic Hysterectomy

Shailesh P. Puntambekar, MS, Seema P. Puntambekar, MS, Yamini Gadkari, DNB, and Suyash Naval, DNB

1137

Lumbo-Aortic Lymph Nodes Dissection in Ten Steps

Maria Artola, MD, Pauline Chauvet, PhD, Benoit Rabischong, MD, PhD, Revaz Botchorishvili, MD, Michel Canis, PhD, and Nicolas Bourdel, MD

1138

PERSPECTIVES

Neuropelvelogy: New Groundbreaking Discipline in Medicine

Marc Possover, MD, PhD, Axel Forman, MD, PhD, Benoit Rabischong, MD, PhD, Nucelio Lemos, MD, PhD, and Vito Chiantera, MD, PhD

1140

Morcellation in Canada: Perspectives on Current Practices and Future Implications

Sukhbir S. Singh, MD, FRCSC, Olga Bougie, MD, FRCSC, Kristina Arendas, MD, FRCSC, George Vilos, MD, FRCSC, FACOG, FSOGC, Catherine Allaire, MD, FRCSC, Philippe Y. Laberge, MD, FRCSC, ACGE, Nicholas Leyland, MD, MHCM, FRCSC, Innée Chen, MD, FRCSC, and Ally Murji, MD, MPH, FRCSC

1142

Table of Contents: November/December 2015 • Volume 22 Number 7 (continued)

REVIEW ARTICLES

- Should Cesarean Scar Defect Be Treated Laparoscopically? A Case Report and Review of the Literature** 1145
Murat Api, MD, PhD, Aysen Boza, MD, Husnu Gorgen, MD, and Olus Api, MD
- Treatment of Women With an Endometrial Polyp and Heavy Menstrual Bleeding: A Levonorgestrel-Releasing Intrauterine Device or Hysteroscopic Polypectomy?** 1153
Myrthe M. van Dijk, MD, Nehalennia van Hanegem, MD, Maria E. de Lange, and Anne Timmermans, MD, PhD
- Lesions of the Broad Ligament: A Review** 1163
Debra S. Heller, MD

ORIGINAL ARTICLES

- One-Year Follow-Up Results of a Multicenter, Single-Arm, Objective Performance Criteria-Controlled International Clinical Study of the Safety and Efficacy of the Minerva Endometrial Ablation System** 1169
Philippe Laberge, MD, FRCSC, ACGE, Jose Garza-Leal, MD, Claude Fortin, MD, FRCSC, Robert Sabbah, MD, FRCSC, Tamas Fulop, MD, Norbert Pásztor, MD, and György Bacsó, MD
One-Year follow-up results of the Minerva Endometrial Ablation demonstrate that the system/procedure is safe, with efficacy being statistically significantly superior when compared to an Objective Performance Criteria control.
- Hysteroscopic Resection in Fertility-Sparing Surgery for Atypical Hyperplasia and Endometrial Cancer: Safety and Efficacy** 1178
Patrizia De Marzi, MD, Alice Bergamini, MD, Stefania Luchini, MD, Micaela Petrone, MD, Gian Luca Taccagni, MD, Giorgia Mangili, MD, Gabriella Colombo, MD, and Massimo Candiani, MD
Hysteroscopic resection of hyperplastic/cancer areas followed by high dosage progestin therapy is a safe and effective approach in the management of ACH and early EC patients wishing to preserve fertility.
- Flexible Carbon Dioxide Laser Fiber Versus Ultrasonic Scalpel in Robot-Assisted Laparoscopic Myomectomy** 1183
Souzana Choussein, MD, Serene S. Srouji, MD, Leslie V. Farland, MSc, and Antonio R. Gargiulo, MD
In robot-assisted laparoscopic myomectomy, the flexible CO₂ laser fiber is a safe alternative to the ultrasonic scalpel and allows the full range of motion of twisted robotic instruments.
- Timing for a Laparoscopic Myomectomy During the Menstrual Cycle** 1191
Jun Hyeok Kang, MD, Woo Young Kim, MD, Kyo Won Lee, MD, PhD, Kye Hyun Kim, MD, PhD, and Taejong Song, MD, PhD
We evaluated whether the different phases (follicular phase, luteal phase, or menstruation) of the menstrual cycle could affect the operative blood loss at the time of a laparoscopic myomectomy.

Table of Contents: November/December 2015 • Volume 22 Number 7 (continued)

- Hysteroscopic Myomectomy of Large Submucous Myomas in a 1-Step Procedure Using Multiple Slicing Sessions Technique** 1196
Mohamed Zayed, MD, PhD, Usama M. Fouda, MD, PhD,
Shereef M. Zayed, MD, Khaled A. Elsetohy, MD, PhD, and
Ahmed T. Hashem, MD, PhD
Our technique of hysteroscopic myomectomy (manual massage and hydromassage) is a safe and effective management for submucous myomas up to 6 cm in diameter.
- Combined Endometrial Ablation and Levonorgestrel Intrauterine System Use in Women With Dysmenorrhea and Heavy Menstrual Bleeding: Novel Approach for Challenging Cases** 1203
Efsthathios P. Papadakis, MD, Sherif A. El-Nashar, MBBCh,
Shannon K. Laughlin-Tommaso, MD, MPH, Sherif A. M. Shazly, MBBCh,
Matthew R. Hopkins, MD, Daniel M. Breitkopf, MD, and
Abimbola O. Famuyide, MBBS
In women with heavy menstrual bleeding and dysmenorrhea, levonorgestrel intrauterine system following endometrial ablation was feasible and can provide additional benefit to endometrial ablation alone.
- Change in Pain and Quality of Life Among Women Enrolled in a Trial Examining the Use of Narrow Band Imaging During Laparoscopic Surgery for Suspected Endometriosis** 1208
Lisa Gallicchio, PhD, Kathy J. Helzlsouer, MD, MHS,
Kevin M. Audlin, MD, Charles Miller, MD, Ryan MacDonald, PhD,
Mary Johnston, RNFA, BSN, CNOR, and Fermin F. Barrueto, MD
Improvements in pain and QOL are similar among patients with endometriosis undergoing surgery with narrow band imaging and white light compared to white light alone.
- Structured Hysteroscopic Evaluation of Endometrium in Women With Postmenopausal Bleeding** 1215
Margit Dueholm, MD, Ina Marie D. Hjorth, BS, Peter Secher, MD,
Annemette Jørgensen, MD, and Gitte Ørtoft, MD
Structured hysteroscopic evaluation of visual endometrial pattern terms increase diagnostic accuracy of hysteroscopy for diagnosis of malignancy in women with postmenopausal bleeding.
- Endometrial Ablation in Women With Abnormal Uterine Bleeding Related to Ovulatory Dysfunction: A Cohort Study** 1225
Alexis N. Hokenstad, MD, Sherif A. El-Nashar, MBBCh,
Zaraq Khan, MBBS, Matthew R. Hopkins, MD, and
Abimbola O. Famuyide, MBBS
Endometrial ablation is an effective and safe treatment for abnormal uterine bleeding related to ovulatory dysfunction.
- Hand-Assisted Laparoscopic Hysterectomy for Large Uteri** 1231
Teresa M. Walsh, MD, Haleh Sangi-Haghpeykar, PhD, Vicky Ng, MD,
Robert Zurawin, MD, and Xiaoming Guan, MD, PhD
Hand-assist laparoscopic hysterectomy for large uteri had similar low rates of complications as compared to open hysterectomy, with shorter hospital stays but longer operative time.

Table of Contents: November/December 2015 • Volume 22 Number 7 (continued)

- Removal of Endometrial Polyps: Hysteroscopic Morcellation versus Bipolar Resectoscopy, A Randomized Trial** 1237
Tjalina W. O. Hamerlynck, MD, Benedictus C. Schoot, MD, PhD, Huib A. A. M. van Vliet, MD, PhD, and Steven Weyers, MD, PhD
Hysteroscopic morcellation is a fast, effective and safe alternative to bipolar resectoscopy for removal of endometrial polyps in day surgery.
- Vaginal Uterine Morcellation Within a Specimen Containment System: A Study of Bag Integrity** 1244
Eugenio Solima, MD, Giuseppe Scagnelli, MD, Veronica Austoni, MD, Andrea Natale, MD, Carlo Bertulesi, MD, Mauro Busacca, MD, and Michele Vignali, MD
We have evaluated the integrity of endoscopic bag after transvaginal in-bag morcellation of uteri requiring vaginal morcellation to be removed during total laparoscopic hysterectomy.
- Exposure of Surgeons to Magnetic Fields during Laparoscopic and Robotic Gynecologic Surgeries** 1247
Jee Soo Park, BS, Jai Won Chung, BS, Soo Beom Choi, MS, Deok Won Kim, PhD, Young Tae Kim, MD, PhD, Sang Wun Kim, MD, PhD, Eun Ji Nam, MD, PhD, and Hee Young Cho, MD
This is the first study to measure and report on levels of exposure to extremely low-frequency magnetic fields to surgeons during laparoscopic and robotic gynecologic surgeries.
- Comprehensive Assessment of the Impact of Laparoscopic Ovarian Cystectomy on Ovarian Reserve** 1252
Yan Ding, MD, Ying Yuan, MD, Jingxin Ding, MD, PhD, Yisong Chen, MD, PhD, Xuyin Zhang, MD, PhD, and Keqin Hua, MD, PhD
Although acute damage to the ovarian reserve was evident in the first postoperative month following laparoscopic ovarian cystectomy of endometrioma, it had recovered by the sixth postoperative month.
- Effect of Intraperitoneal Bupivacaine on Postoperative Pain in the Gynecologic Oncology Patient** 1260
Colleen Rivard, MD, Rachel Isaksson Vogel, MS, and Deanna Teoh, MD
The use of an intraperitoneal local anesthetic was associated with improved pain control in patients undergoing laparoscopic surgery with a gynecologic oncologist.
- Routine Monitoring of Liver, Renal, and Hematologic Tests After Single- or Double-Dose Methotrexate Treatment for Ectopic Pregnancies After In Vitro Fertilization** 1266
Nigel Pereira, MD, Jennifer L. Bender, BS, Kolbe Hancock, MD, Jovana P. Lekovich, MD, Rony T. Elias, MD, Isaac Kligman, MD, and Zev Rosenwaks, MD
Our findings suggest that repeating liver/renal function tests or a complete blood count on day 7 after single or double dose methotrexate treatment for ectopic pregnancies may not be necessary in patients with normal baseline testing on day 1.

Table of Contents: November/December 2015 • Volume 22 Number 7 (continued)

Validation of the VBLaST: A Virtual Peg Transfer Task in Gynecologic Surgeons Christopher Awtrey, MD, Amine Chellali, PhD, Steven Schwaitzberg, MD, Suvranu De, ScD, Daniel Jones, MD, and Caroline Cao, PhD <i>A virtual reality peg transfer task, (VBLaST) was validated in gynecologic surgeons and trainees.</i>	1271
Laparoscopic Hysterectomy and Urinary Tract Injury: Experience in a Health Maintenance Organization Jasmine Tan-Kim, MD, Shawn A. Meneff, MD, Caryl S. Reinsch, MD, Cristina H. O'Day, MD, Judith Bebhuk, ScD, John S. Kennedy, MD, and Emily L. Whitcomb, MD <i>Urinary tract injury occurred in 1.3% of laparoscopic hysterectomies, with ureteral injuries being almost as common as bladder injuries.</i>	1278
INSTRUMENTS AND TECHNIQUES	
Robotic Shaving Technique in 25 Patients Affected by Deep Infiltrating Endometriosis of the Rectovaginal Space Antonio Pellegrino, MD, Gianluca Raffaello Damiani, MD, Claudia Trio, MD, Paolo Faccioli, MD, Paolo Croce, MD, Fulvio Tagliabue, MD, and Emanuele Dainese, MD <i>Removal of endometriotic nodules with rectal shaving by robotic approach.</i>	1287
Low Pain Score After Total Laparoscopic Hysterectomy and Same-Day Discharge Within Less Than 5 Hours: Results of a Prospective Observational Study Olivier Donnez, MD, PhD, Jacques Donnez, MD, PhD, Marie-Madeleine Dolmans, MD, PhD, Alice Dethy, MD, Marie Baeyens, MD, and John Mitchell, MD <i>Laparoscopic hysterectomy with same-day discharge is feasible, with low levels of pain and hospital stay of less than 5 hours.</i>	1293
CASE REPORTS	
Accessory Cavitated Uterine Mass: A Rare Cause of Severe Dysmenorrhea in Young Women P. G. Paul, MBBS, DGO, Gaurav Chopade, MBBS, MS, DNB, Tanuka Das, MBBS, MS, DNB, N. Dhivya, MBBS, MS, Saurabh Patil, MBBS, MS, and Manju Thomas, MBBS, MS <i>Describing three case reports of rare Mullerian anomaly called accessory cavitated uterine mass (ACUM) seen in young women less than 30 yrs of age presenting with severe dysmenorrhea.</i>	1300
Indocyanine Green Fluorescence Imaging in the Surgical Management of an Iatrogenic Lymphatic Fistula: Description of a Surgical Technique Andrea Papadia, MD, PhD, Sara Imboden, MD, Stefan Mohr, MD, Susanne Lanz, MD, Konstantinos Nirgianakis, MD, and Michael D. Mueller, MD <i>A technique of Indocyanine Green Fluorescence imaging guided laparoscopic management of a iatrogenic lymphatic fistula not responding to conservative treatment is presented.</i>	1304

Table of Contents: November/December 2015 • Volume 22 Number 7 (continued)

Acute Colonic Pseudo-Obstruction (Ogilvie's Syndrome) Following Total Laparoscopic Hysterectomy 1307

Monique Cebola, BMED, FRANZCOG,
Eliza Eddy, BSci(Med), MBBS, MRANZCOG, Suzanne Davis, MBBS, and
Laura Chin-Lenn, MBBS, FRACS

This case report describes Acute Colonic Pseudo-Obstruction (Ogilvie's Syndrome) following total laparoscopic hysterectomy, and a brief discussion in light of current literature.

A Case of Extragenital Teratoma in the Pouch of Douglas and Literature Review 1311

Mamoru Kakuda, MD, Shinya Matsuzaki, PhD, MD, Eiji Kobayashi, MD,
Kiyoshi Yoshino, PhD, MD, Eiichi Morii, PhD, MD, and
Tadashi Kimura, PhD, MD

A rare case of extragenital teratoma in the pouch of Douglas that appeared to be a parasitic dermoid cyst, and a literature review on the parasitic cyst located in the pouch of Douglas.

LETTERS TO THE EDITOR

Hysteroscopic Resection in Fertility-Sparing Surgery for Atypical Hyperplasia and Endometrial Cancer: How Important Are Intrauterine Adhesions? 1318

Tarek Shokeir, MD

Reply to "Hysteroscopic Resection in Fertility-Sparing Surgery for Atypical Hyperplasia and Endometrial Cancer: How Important are Intrauterine Adhesions?" 1319

Patrizia De Marzi, MD, Alice Bergamini, MD, Stefania Luchini, MD,
Micaela Petrone, MD, Gianluca Taccagni, MD, Giorgia Mangili, MD,
Gabriella Colombo, MD, and Massimo Candiani, MD