

Videodensitometric time-density curve change after alcohol septal ablation of obstructive hypertrophic cardiomyopathy

A. Nemes · A. Kalapos · V. Sasi · T. Ungi · I. Ungi ·
T. Forster · R. Sepp

Published online: 27 November 2012
© Springer Media / Bohn Stafleu van Loghum 2012

Abstract A recently developed computerized method for estimation of myocardial perfusion, based on the analysis of the time-density curves, is demonstrated to assess myocardial blush over a selected myocardial region of interest in a patient with obstructive hypertrophic cardiomyopathy before and after alcohol septal ablation.

Keywords Blush · Obstructive hypertrophic cardiomyopathy · Percutaneous transluminal septal myocardial ablation · Videodensitometry

A 35-year-old female patient with obstructive hypertrophic cardiomyopathy (HOCM), causing New York Heart Association Class III symptoms, underwent alcohol septal ablation [1, 2]. Before and after ablation, coronary

angiograms were recorded on the left anterior descending artery, and subsequently phase-matched digital subtraction angiograms have been performed on the recordings off-line. The recently developed computerized method for estimation of myocardial perfusion, based on the analysis of the time-density curves (TDC), was used to assess myocardial blush over a selected myocardial region of interest representing the area supplied by the ablated septal branch [3–5]. The ratio of G_{\max} (defined as maximal amplitude of the TDC) and T_{\max} (defined as the time to reach G_{\max}) was reduced after alcohol ablation compared with pre-procedural levels indicating reduced perfusion in the ablated septal area (Fig. 1). This new method may allow evaluation of myocardial perfusion parameters, and may assist to judge the success of alcohol ablation in HOCM.

A. Nemes · A. Kalapos · V. Sasi · T. Ungi · I. Ungi · T. Forster ·
R. Sepp
Division of Invasive Cardiology, Department of Cardiology,
Medical Faculty, Albert Szent-Györgyi Clinical Center, University
of Szeged, Szeged, Hungary

A. Nemes (✉)
2nd Department of Medicine and Cardiology Center, Medical
Faculty, Albert Szent-Györgyi Clinical Center, University of
Szeged, Korányi fasor 6, PO Box 427, 6720, Szeged, Hungary
e-mail: nemes.attila@med.u-szeged.hu

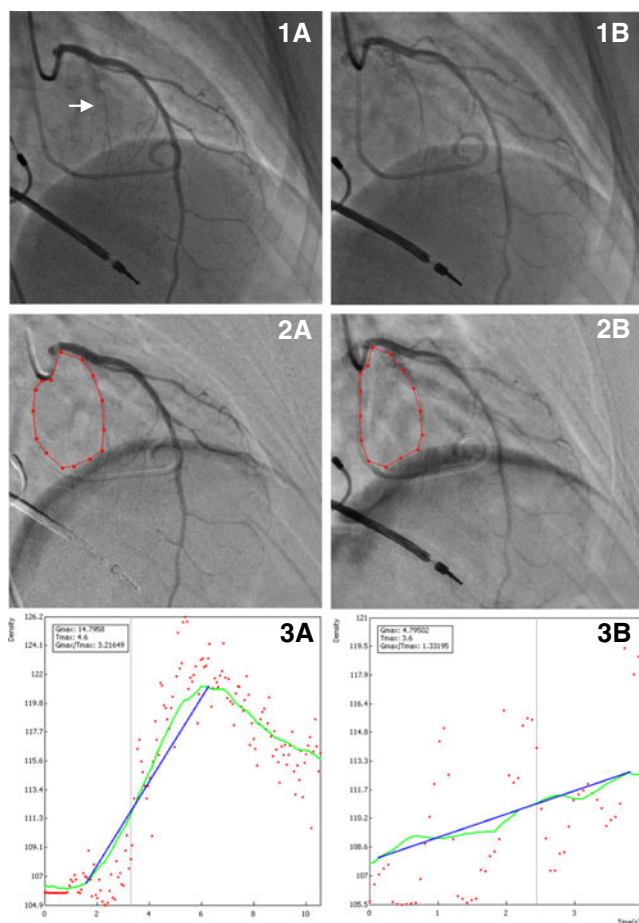

Fig. 1 Digital subtraction angiographic and videodensitometric changes after alcohol ablation in obstructive hypertrophic cardiomyopathy. Insert 1. Coronary angiographic images of the left anterior descending coronary artery shown from the cranial-right anterior oblique orientation in an HOCM patient before (1A) and after (1B) alcohol ablation. Arrow indicates a sub-branch of the first septal perforator artery which was ablated during the procedure. The absence of the branch is evident on the post-procedure angiogram (1B). Insert 2. Digital subtraction angiographic images shown from the same orientation as Insert 1, before (2A) and after (2B) alcohol ablation. The region of interest (ROI), encircled in red, represents the area supplied by the ablated branch. Myocardial blush is represented by greyish opacification of the microvasculature, which is seemingly reduced after ablation (2B). Insert 3. Time-density curves based on videodensitometric evaluation of density in the region of interest from Insert 2 indicating myocardial perfusion before (3A) and after (3B) alcohol ablation. The rise and fall of density (y axis) as a function of time (x axis) is represented by a green curve (time-density curve, TDC). The maximal amplitude of TDC is defined as G_{\max} , while the time to reach G_{\max} is defined as T_{\max} . Both values were automatically computed and their ratio (G_{\max}/T_{\max}) was used as a parameter of myocardial perfusion changes. The ratio of G_{\max}/T_{\max} was reduced after alcohol ablation compared with pre-procedural levels (3.21 vs. 1.33) indicating reduced perfusion in the ablated septal area

Acknowledgments We gratefully acknowledge the skilled assistance of the nursing staff of Cardiac Catheterization Unit (Head: Imre Ungi, MD, PhD). Dr. Attila Nemes holds a János Bolyai Research Fellowship (Budapest, Hungary).

References

1. Gersh BJ, Maron BJ, Bonow RO, et al. 2011 ACCF/AHA guideline for the diagnosis and treatment of hypertrophic cardiomyopathy: a report of the American College of Cardiology Foundation/American Heart Association Task Force on Practice Guidelines. *J Am Coll Cardiol*. 2011;58:e212–60.
2. Seggewiss H, Rigopoulos A, Welge D, et al. Long-term follow-up after percutaneous septal ablation in hypertrophic obstructive cardiomyopathy. *Clin Res Cardiol*. 2007;96:856–63.
3. Ungi T, Ungi I, Jónás Z, et al. Myocardium selective densitometric perfusion assessment after acute myocardial infarction. *Cardiovasc Revasc Med*. 2009;10:49–54.
4. Ungi T, Zimmermann Z, Balázs E, et al. Vessel masking improves densitometric myocardial perfusion assessment. *Int J Cardiovasc Imaging*. 2009;25:229–36.
5. Nagy FT, Sasi V, Ungi T, et al. Correlations between myocardium selective videodensitometric perfusion parameters and corrected TIMI frame count in patients with normal epicardial coronary arteries. *Int J Cardiol*. 2012;155:498–501.